

MANAGEMENT OF CLEFT MAXILLA

Prof. Dr. Dr. Srinivas Gosla Reddy

MBBS, MDS, FRCS (Edin.), FDSRCS (Edin), FDSRCS (Eng.), FDSRCPS (Glasg.), PhD

Dr. Rajgopal R. Reddy

MBBS, BDS, FDSRCPS (Glasg.), PhD

Prof. Dr. S. B. V. Ramana Reddy

MDS M.OrthoRCS (Lond.) (Glas.)

Dr. Mallikarjun Reddy MDS (Ortho)

Dr. Ashish Fanan M.D.S.

Dr. Avni Pandey M.D.S.

**GSR Institute of Craniofacial Surgery,
Hyderabad India**



www.craniofacialinstitute.org

Prof. Dr. Dr. Srinivas Gosla Reddy

MBBS, MDS, FRCS (Edin.), FDSRCS (Edin), FDSRCS (Eng.), FDSRCPS (Glasg.), PhD

Dr. Rajgopal R. Reddy

MBBS, BDS, FDSRCPS (Glasg.), PhD

Dr. Ashish Fanan M.D.S.

Dr. Avni Pandey M.D.S.

**GSR Institute of Craniofacial Surgery,
Hyderabad India**



GSR Institute of Facial Plastic Surgery



- Non-profit hospital established in 1996
- Dedicated Cleft & Craniofacial Centre of Excellence
- Presently 1,600 cleft and craniofacial surgeries are done every year
- 3 surgeons and 4 fellows with full support team
- More than 30,000 documented cleft & craniofacial surgeries have been performed since 1996
- 600 primary new born cleft children are registered every year



www.craniofacialinstitute.org

Correction of cleft maxilla



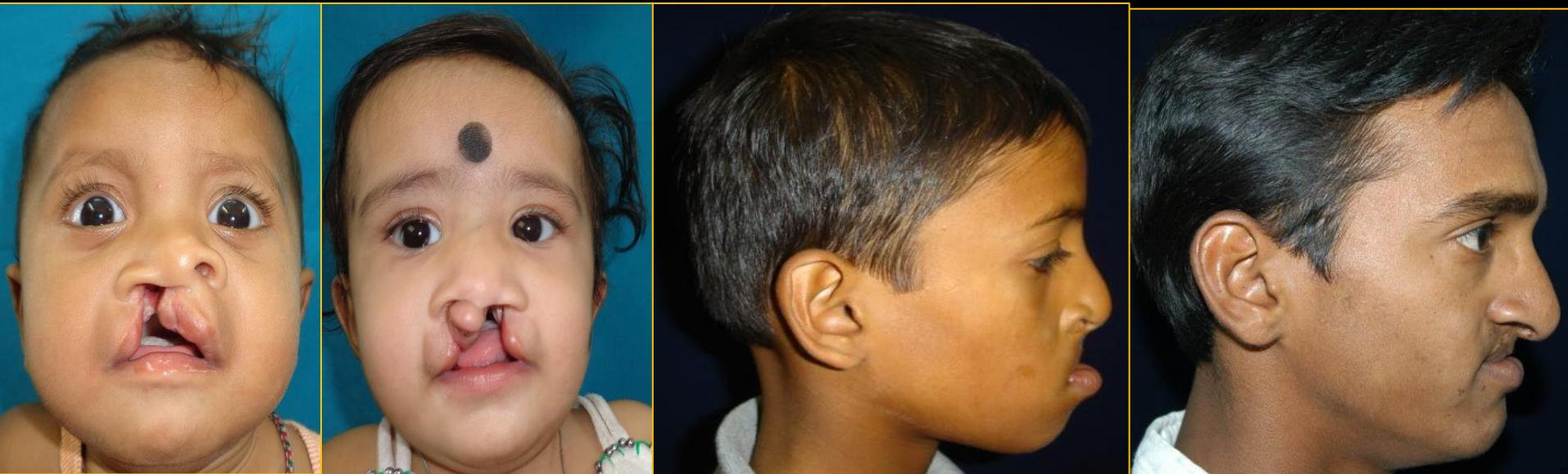

- ✓ Before primary lip repair (NAM)
- ✓ At the time of primary lip repair
- ✓ At mixed dentition phase
- ✓ After completion of growth



Before primary lip repair (NAM)

Presurgical Nasoalveolar Orthopedic Molding in Primary Correction of the Nose, Lip, and Alveolus of Infants Born With Unilateral and Bilateral Clefts

BARRY H. GRAYSON, DDS
COURT B. CUTTING, M.D.

This addendum to the "State of the Art Dental Treatment of Preadental and Infant Patients With Clefts and Craniofacial Anomalies," by Prahl-Andersen (*Cleft Palate Craniofac J*. 2000;37:528–532), offers an extended perspective on this controversial subject. This article reviews the role of combined nasal and alveolar (nasoalveolar) molding in the primary correction of the nose, lip, and alveolus of infants born with unilateral and bilateral clefts. The background of presurgical nasoalveolar orthopedic molding, the technique, and the literature are presented. The proposed benefits of treatment from the traditional techniques of presurgical orthopedics have been shown to be unsubstantiated (Kuijpers-Jagtman and Prahl, 1996). A close comparison of the proposed benefits of earlier forms of presurgical orthopedics, along with those of the current technique of nasoalveolar molding, is presented.

KEY WORDS: *bilateral unilateral cleft lip and palate, gingivoperiosteoplasty, nasal stent, nasoalveolar molding, nonsurgical columella elongation, presurgical orthopedics*



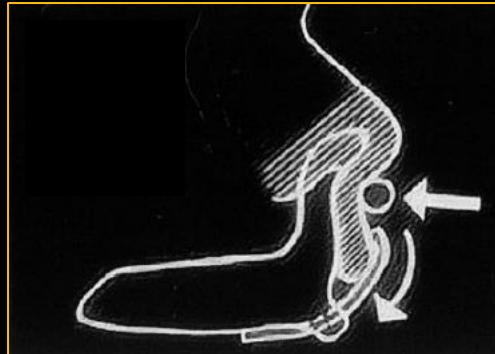

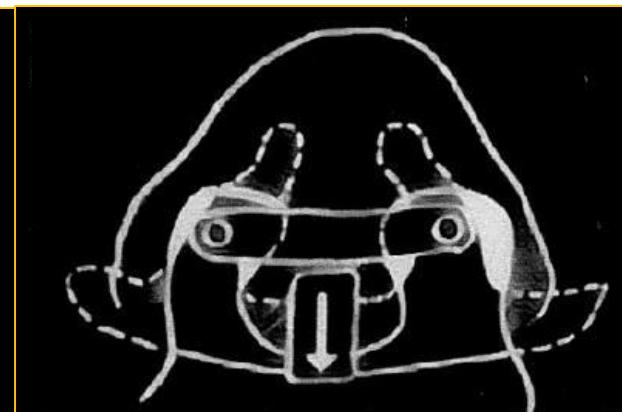

Presurgical Nasoalveolar Orthopedic Moulding in Primary Correction of the Nose, Lip, and Alveolus of Infants Born with Unilateral and Bilateral Clefts

Dr. Barry H. Grayson, DDS · Dr. Court B. Cutting, M.D. *The Cleft Palate-Craniofacial Journal* Vol 38, Issue 3, pp 193 – 198, May.2001

www.craniofacialinstitute.org



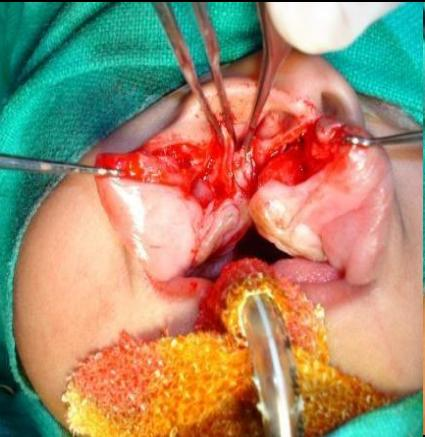

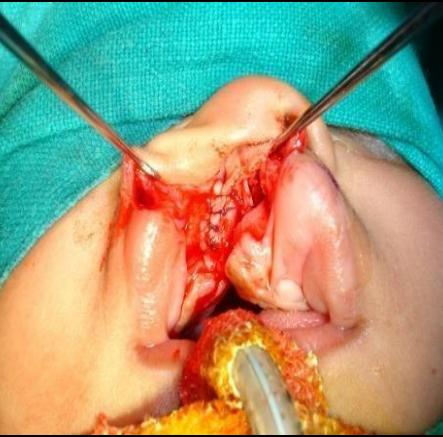

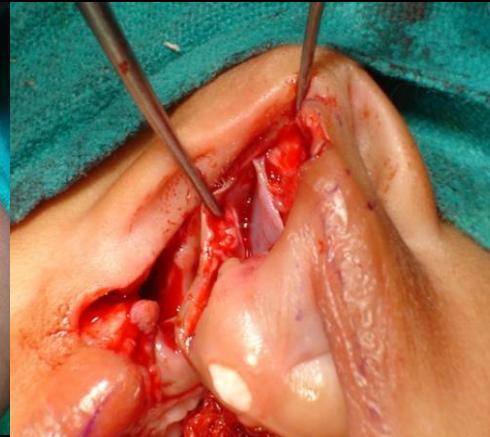

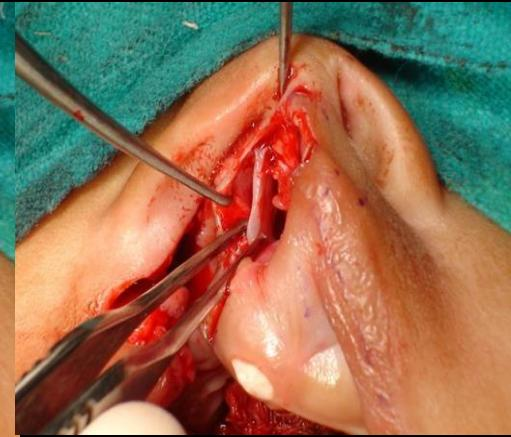

Perialveoplasty

Septoplasty



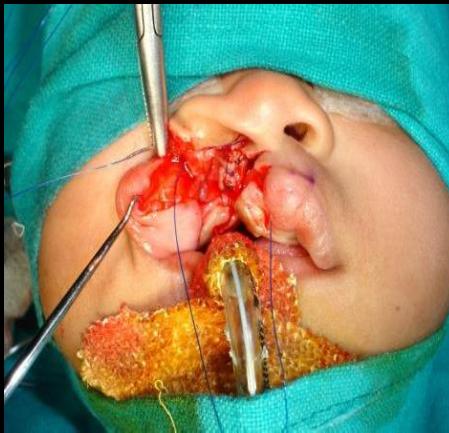

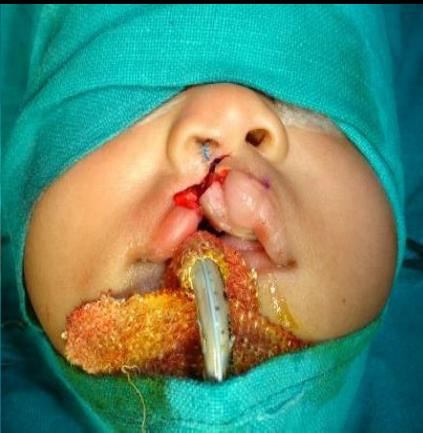

Ala Nasalis suture Stabilization with
contra lateral side

Source:

Afroze Incision for Functional Cheiloplasty, Technical Note

Gosla Srinivas Reddy et. al.; J. Craniofac. Surg. 20(8):1733-1736, September 2009.



www.craniofacialinstitute.org

At the time of primary lip repair (Morphofunctional Cleft Lip Repair-Perialveoplasty)



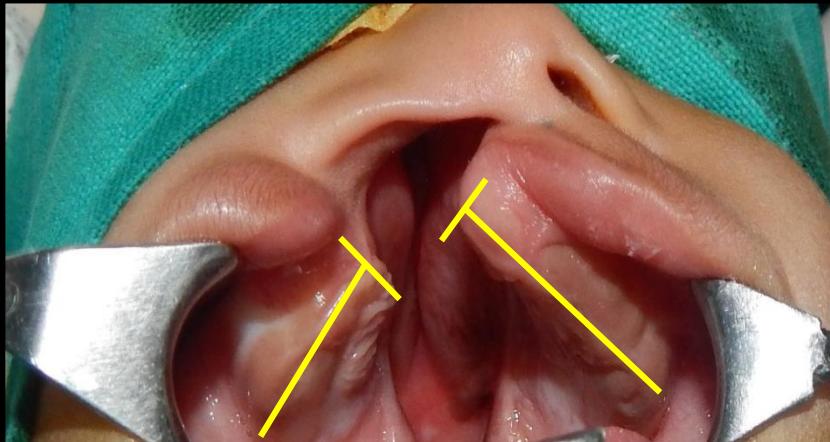

At the time of lip repair



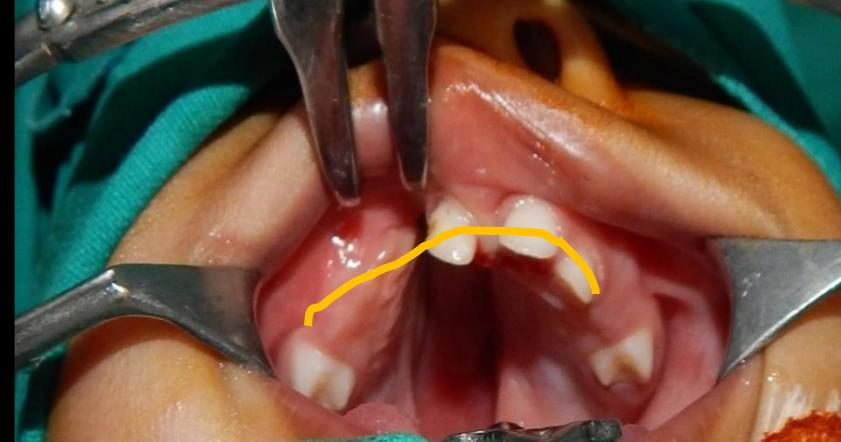

At the time of palate repair



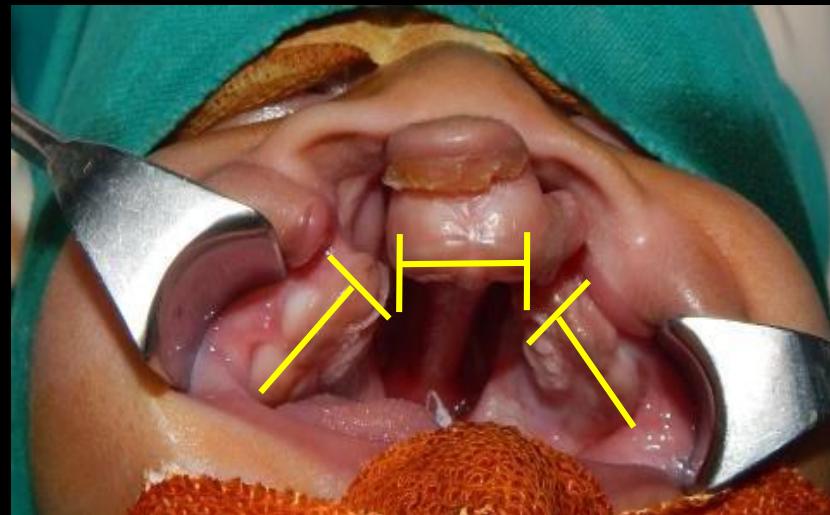

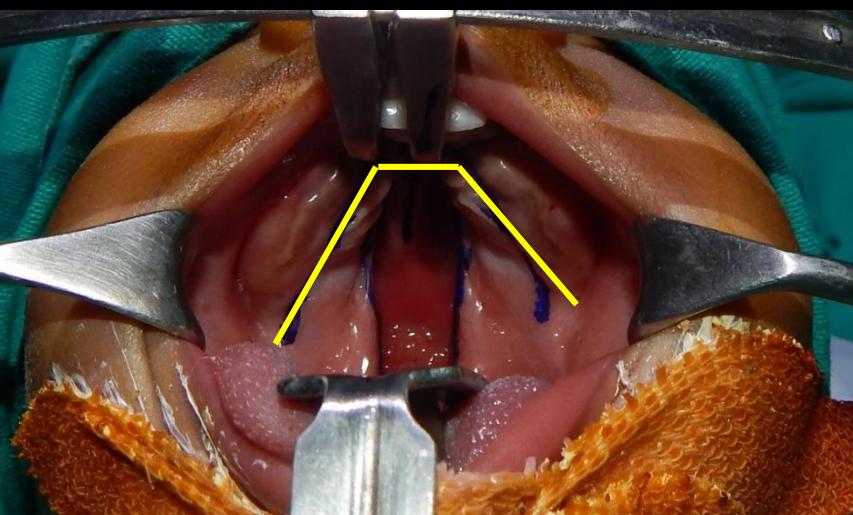

Morpho-functional repair of complete unilateral cleft lip to achieve aesthetic balance between the lip and nose: an evidence based study Gosla-Reddy, S. et al. International Journal of Oral and Maxillofacial Surgery, Volume 44 , e13 - e14, 2015.

Mixed dentition phase Orthodontics



Orthodontic Procedure in Mixed Dentition

Increase transverse dimension by palatal expansion.



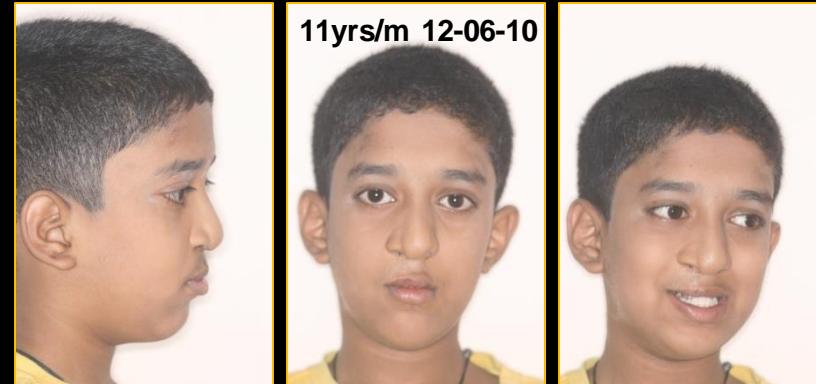

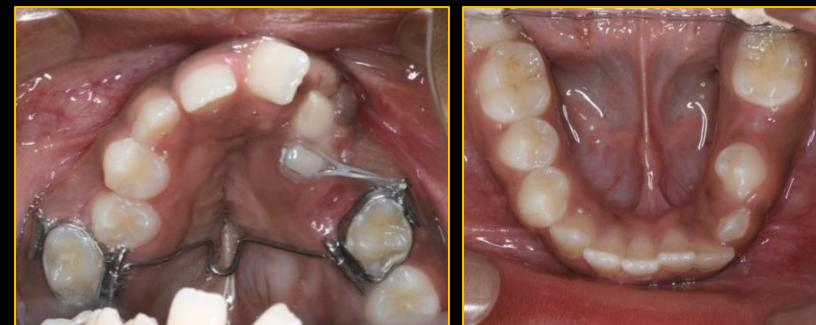

Principles

- Biphasic upper arch expansion.
- Flattening of curve of Spee.
- Creating normal arch template for the mandible.
- Decompensation of upper and lower arches.
- Alignment and levelling of upper arch.





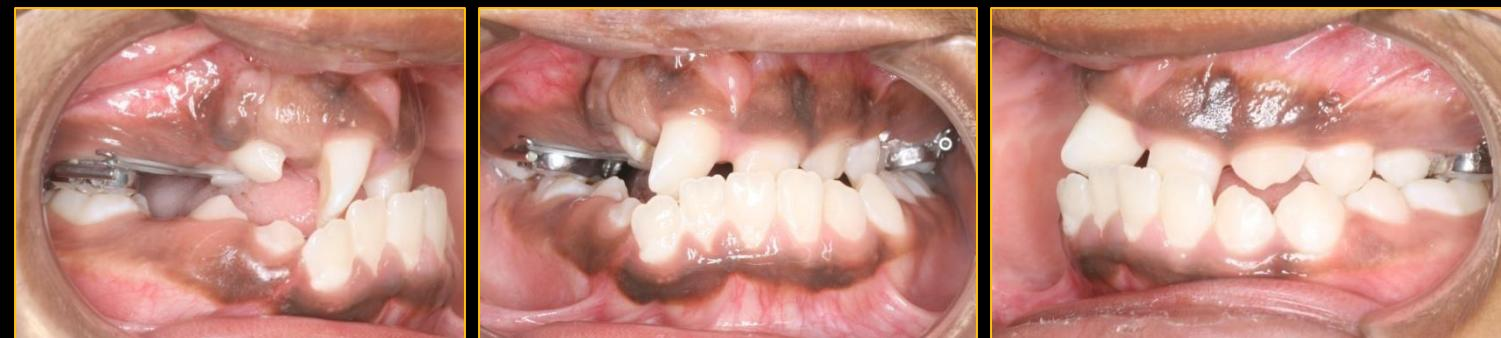

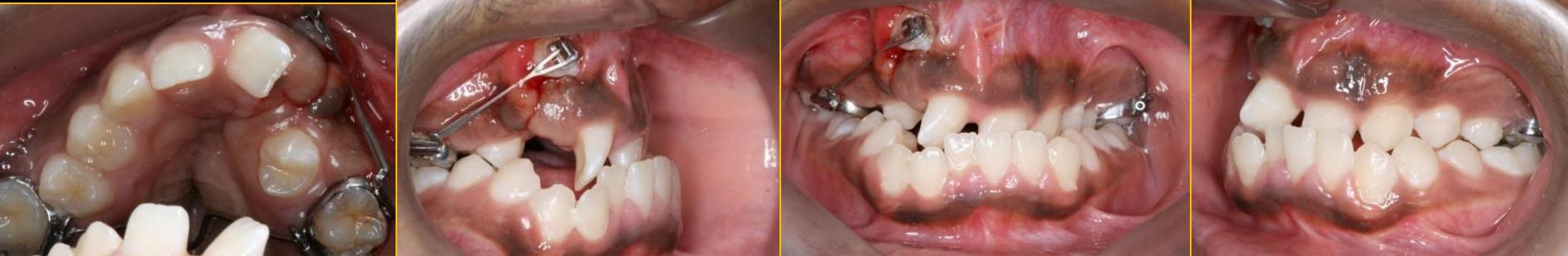

2012



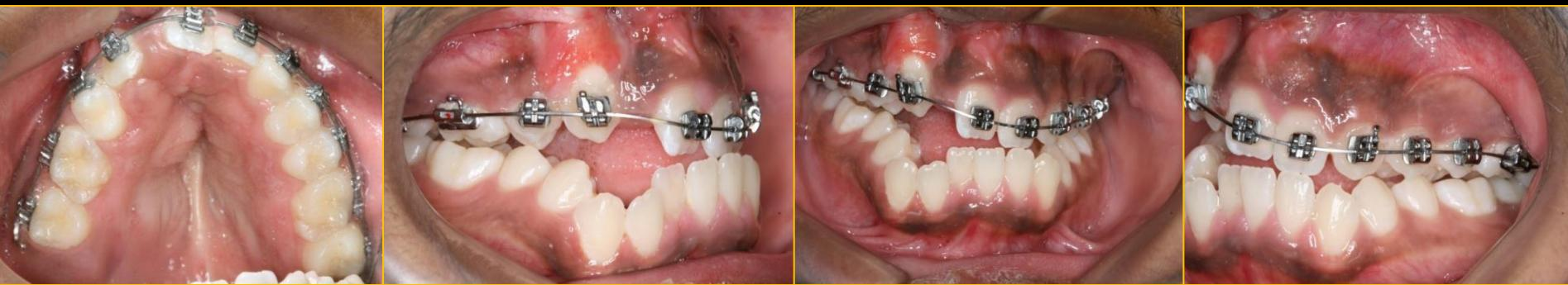

2014



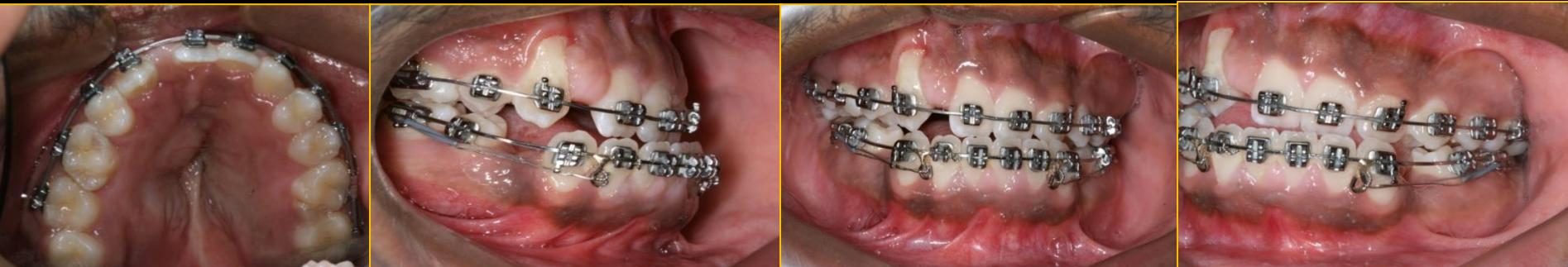

2017



www.craniofacialinstitute.org



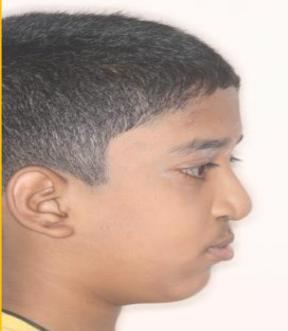

2010



2011



2013

2017





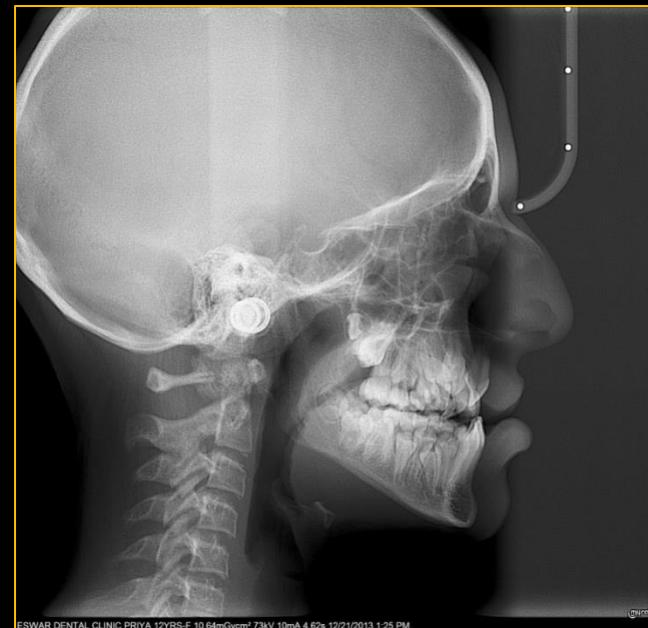

2010



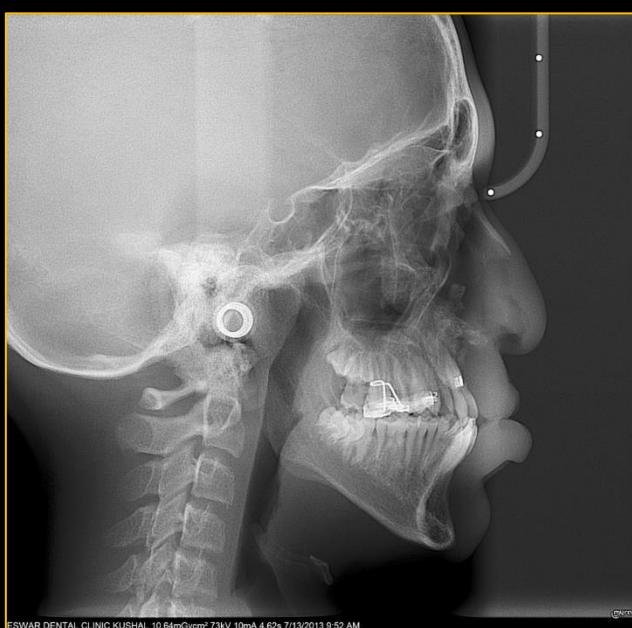

2013



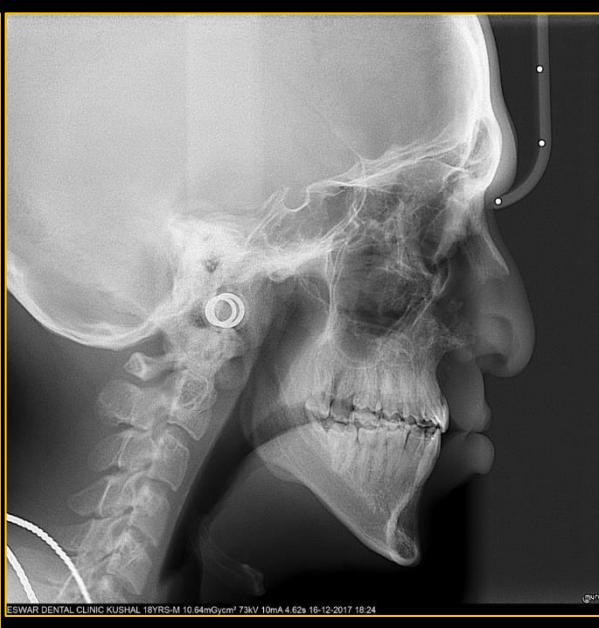

2017



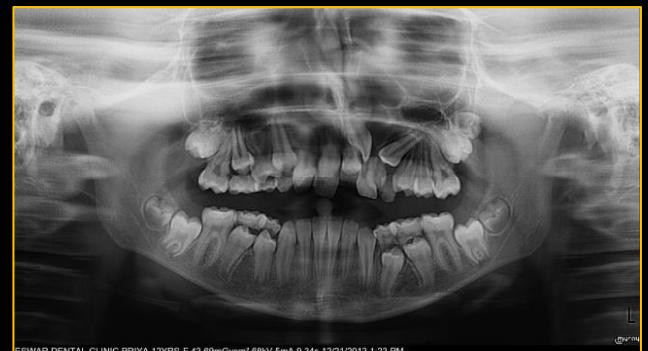

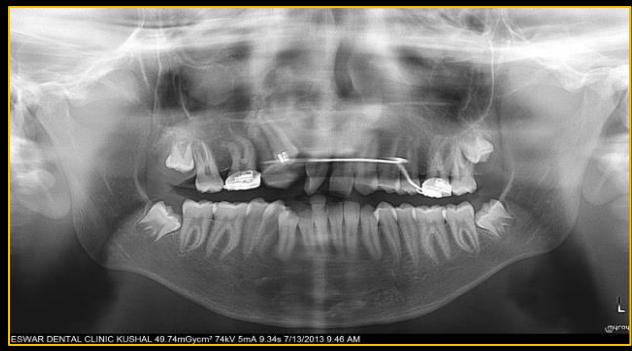

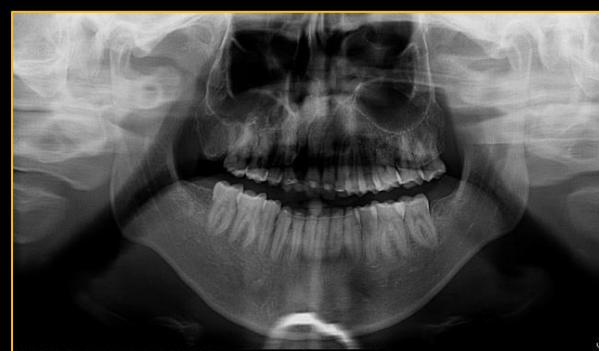

www.craniofacialinstitute.org

Secondary Cleft Maxilla Surgery



Secondary Cleft Maxilla

0/2012
0:26.00
IMA 22
R

sensation
CT 20



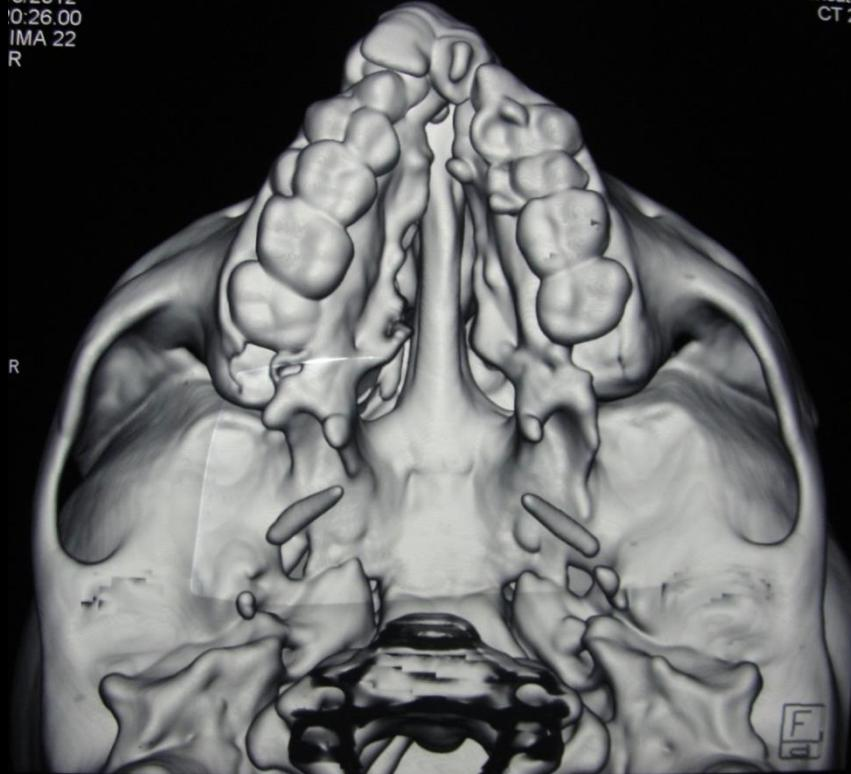

Scar

- Scar in the midline of the palate extends not only antero-posteriorly but also superiorly

Skeletal Considerations

- Loss of the bony support anteriorly in the cleft alveolus and medially in the cleft maxilla.



Secondary Cleft Maxilla



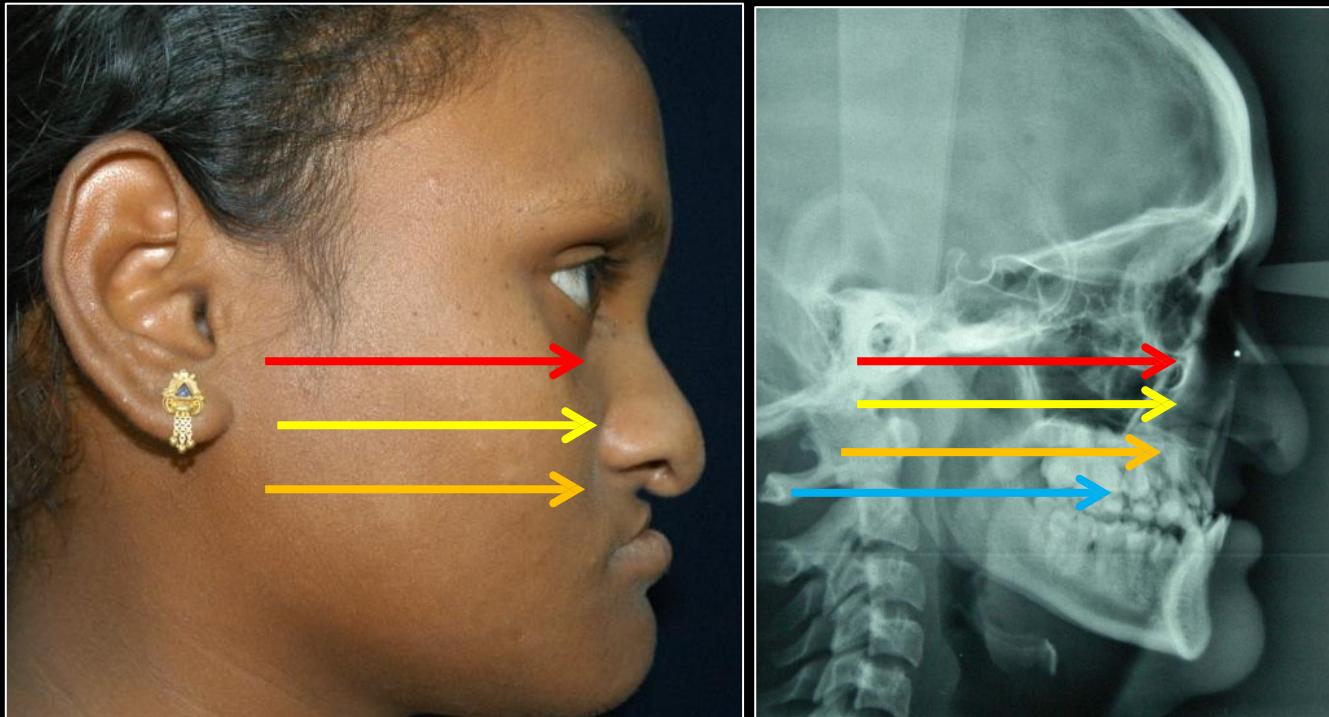

Skeletal Considerations

- Midfacial Skeletal Hypoplasia
 - Infraorbital
 - Nasolabial
 - Maxilla
 - Dentoalveolar



Principles of Correcting Secondary Cleft Maxilla

Surgical:

1. Restore horizontal and vertical dimension of lip
2. Bone grafting and palatal fistula closure
3. Midfacial Advancement (Orthognathic surgery or Distraction)
4. Rhinoplasty (Balanced rotation & Projection)



How to decide the treatment
plan

Distraction

VS.

Orthognathic surgery??



Distraction vs Osteotomy????

	Distraction	Osteotomy
Need for bone grafting	Not necessary even for defects > 20 mm	Necessary for defects >10 mm
Control over movement	3 Dimensional	2 Dimensional
On infants and children	Can be done	Think about permanent teeth and sufficiency of bone
Distortion and loading of the TMJ	Does not cause	Risk of causing
Damage to the inferior alveolar nerve	Does not cause	Risk of causing
Increasing ramus height	Possible	Not Possible
Cost	Expensive (distractors and equipment)	Relatively inexpensive
Time	Takes time	Quick Fix Method



Indications of Lefort Osteotomy

- Scarring of the palate is minimal.
- Amount of movement required less than 6 mm
- When pharyngeal flap is not present.

Indications of Distraction

- Scarring of the palate is present
- Amount of movement required more than 6 mm
- When pharyngeal flap is present.
- Tongue flap or any local flap done for Fistula Closure.



High Lefort I Osteotomy

Deficiency affecting at

- Piriform
- Infra orbital
- Malar
- Subzygomatic



LeFort I



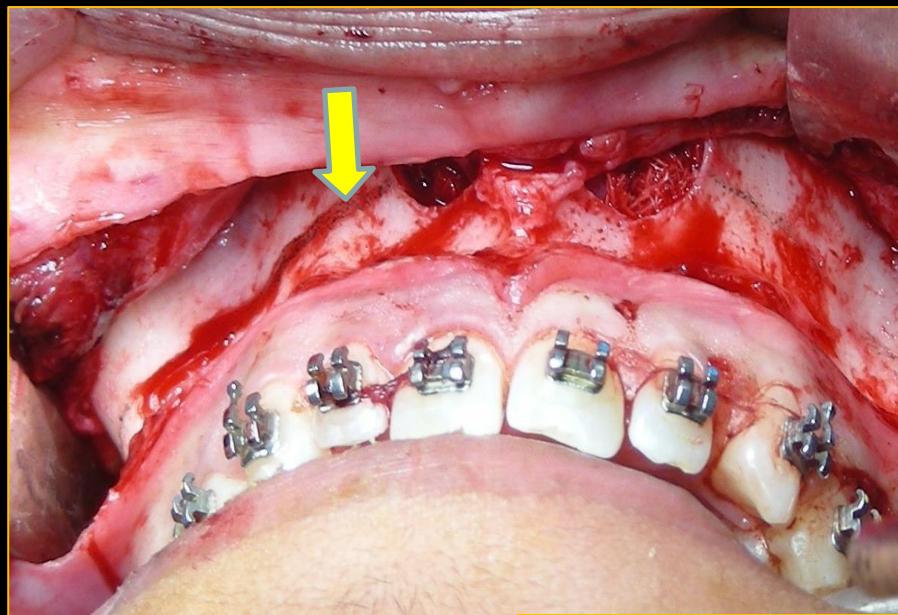

High LeFort I



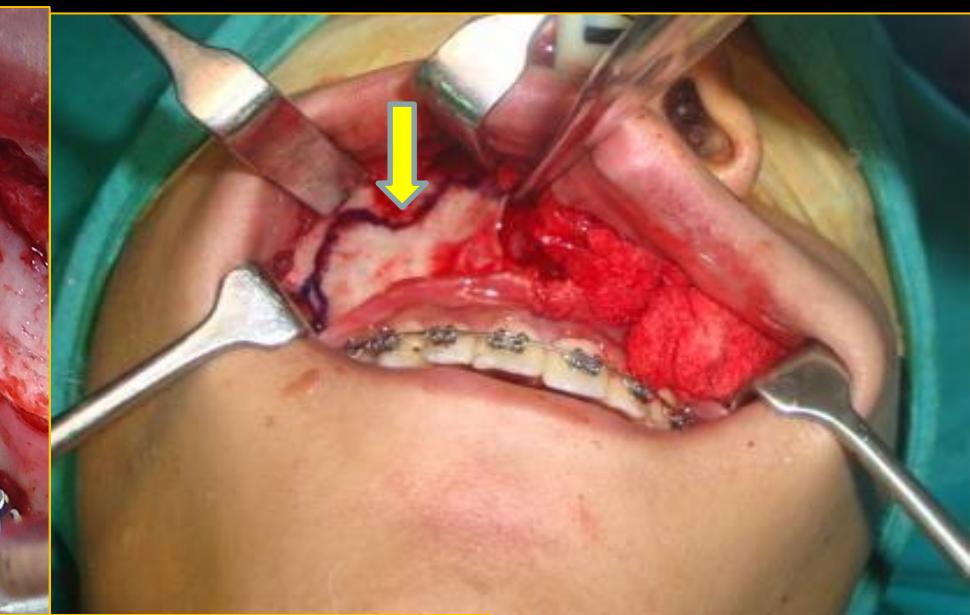

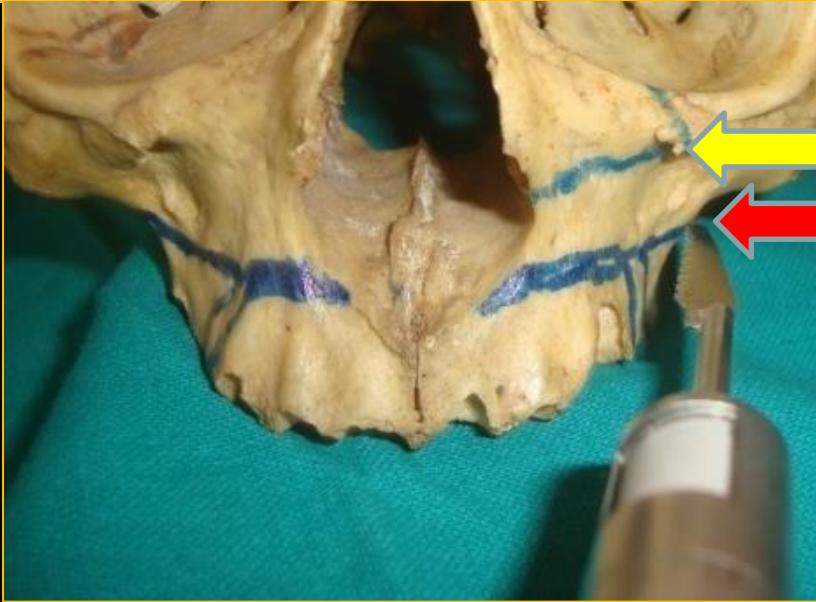

High LeFort I
LeFort I



Pre surgical work up

- Complete orthodontics
- Restorative dentistry if required
- Oral prophylaxis
- 2 sets of dental cast
- Pre op OPG & Lateral cephalogram
- Extra oral, intra oral & occlusion photos
- Eyelet placement under LA. 6 in each arch
- Splint fabrication



Planning

It remains same for either Distraction or Orthognathic surgery.

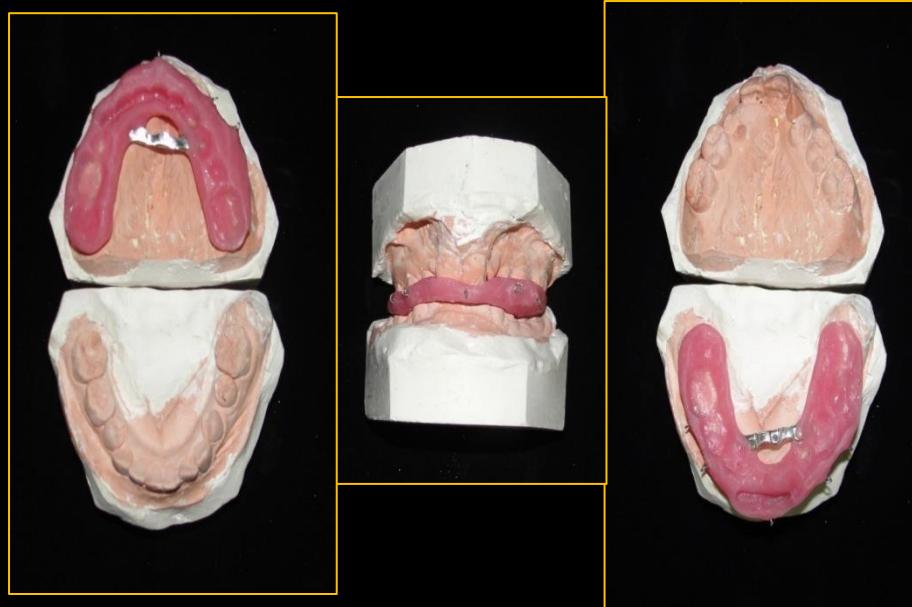

Splint

- To guide the maxilla into the desired occlusion.
- To counter the unfavorable movements due scar formation.
- Cross bar prevents posterior collapse of the arch.
- Fixation of the long rigid plate for arch stability.

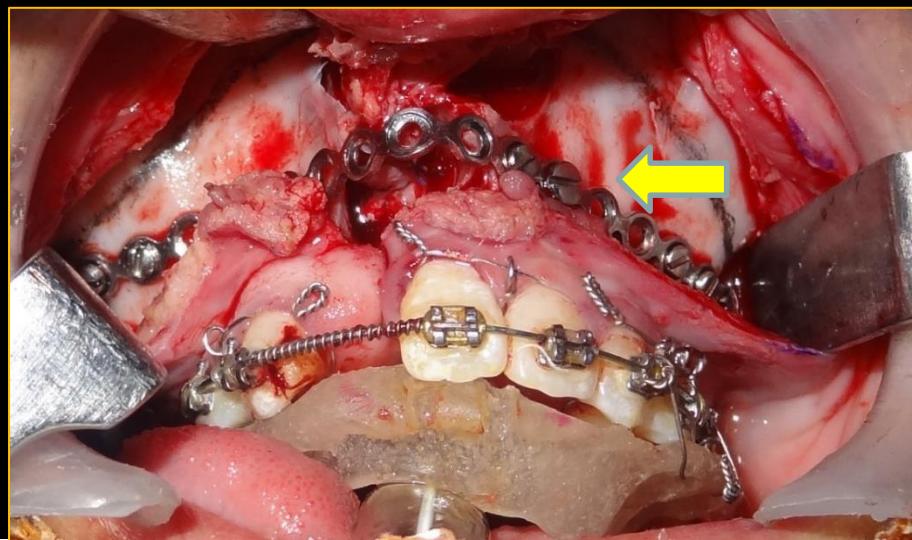

Surgical Procedure : Orthognathic Surgery (6 mm)



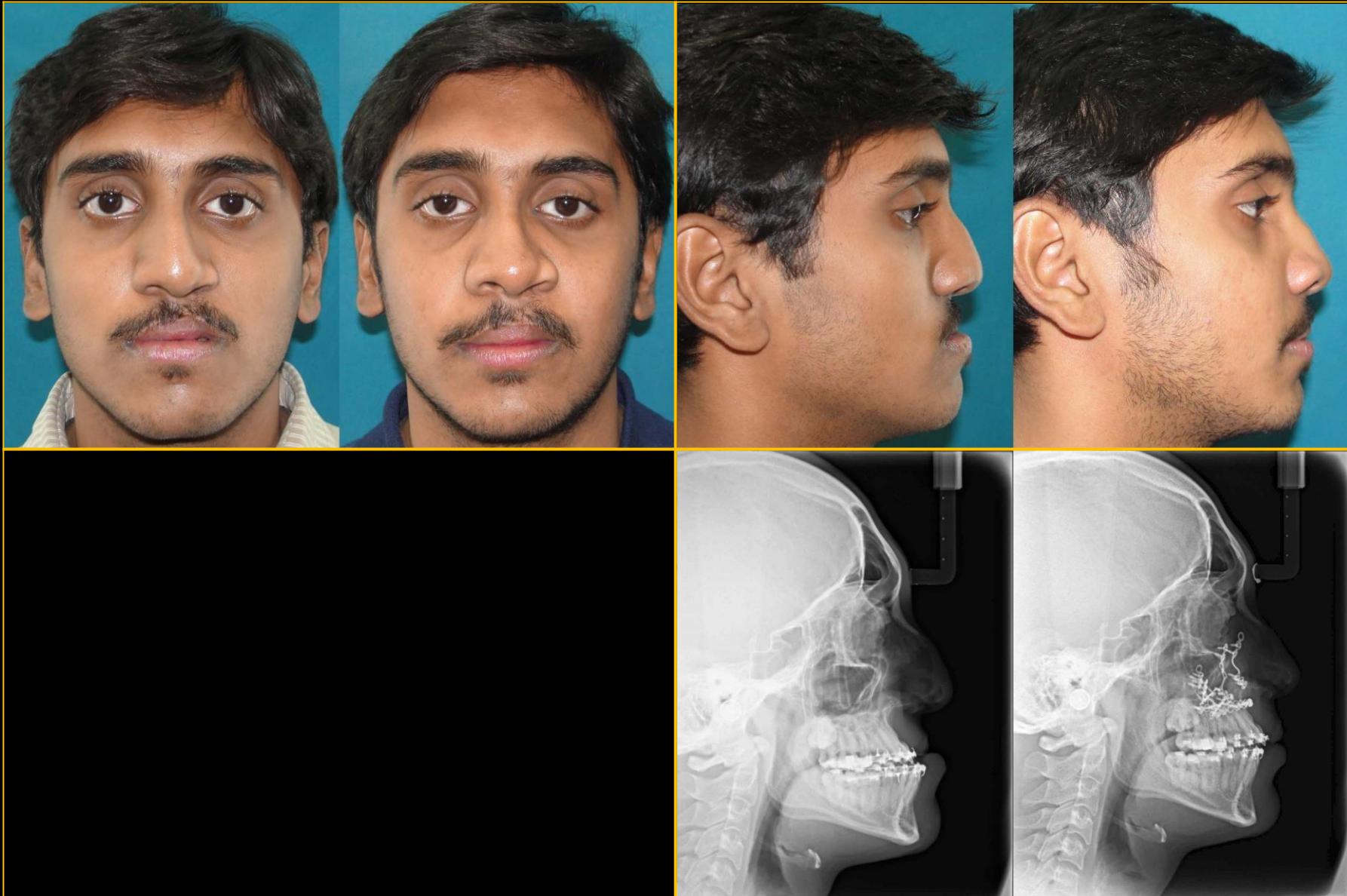

www.craniofacialinstitute.org

Lefort I Advancement (4 mm) + BSSO (6 mm set back)+ Genioplasty
10 mm Discrepancy



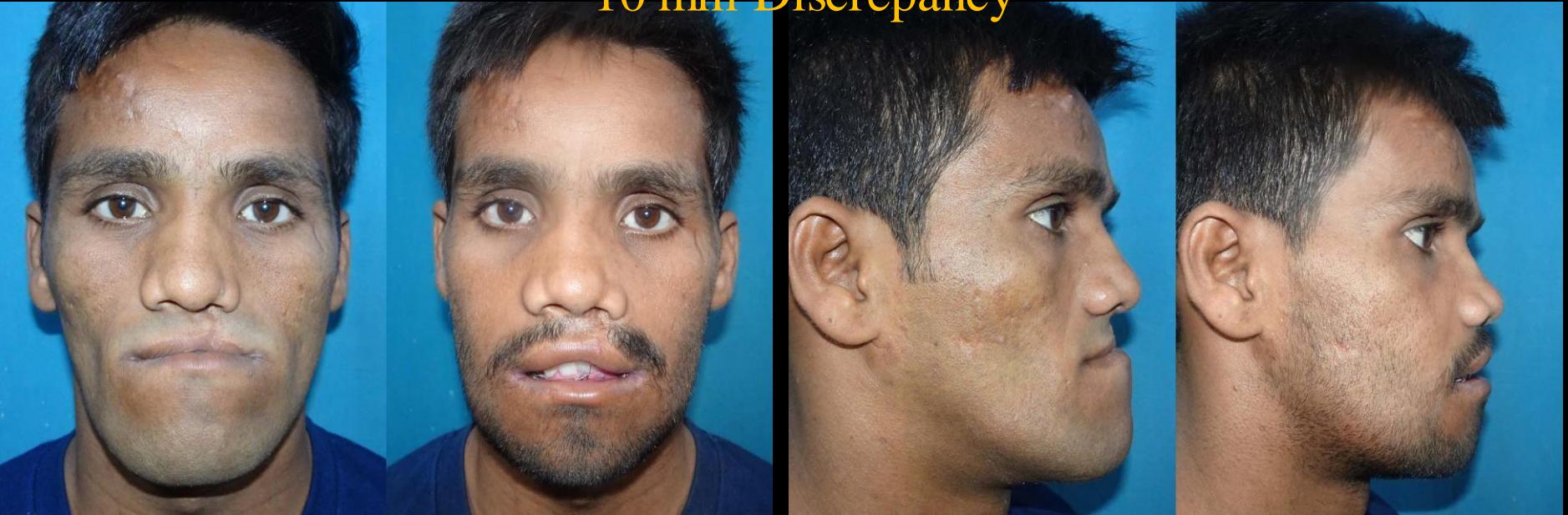

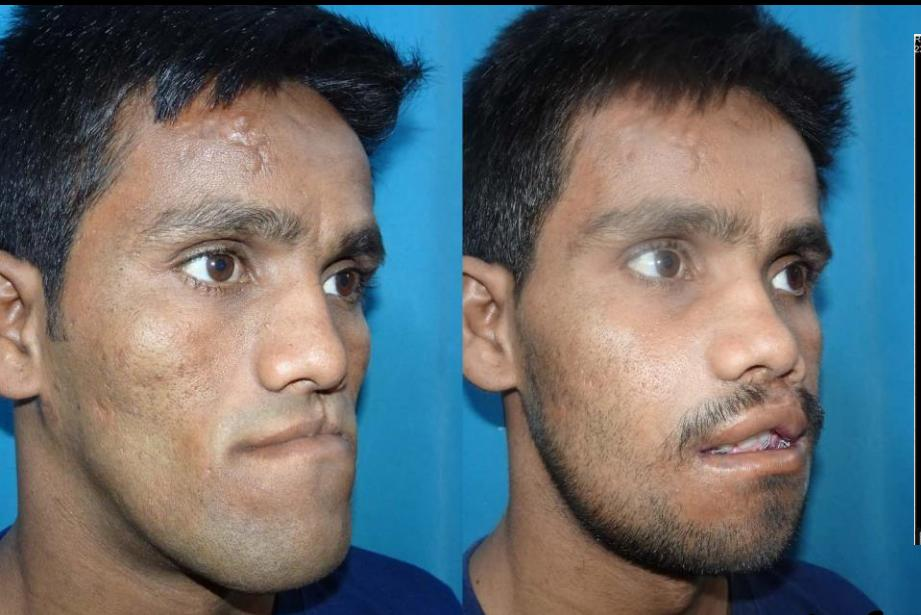

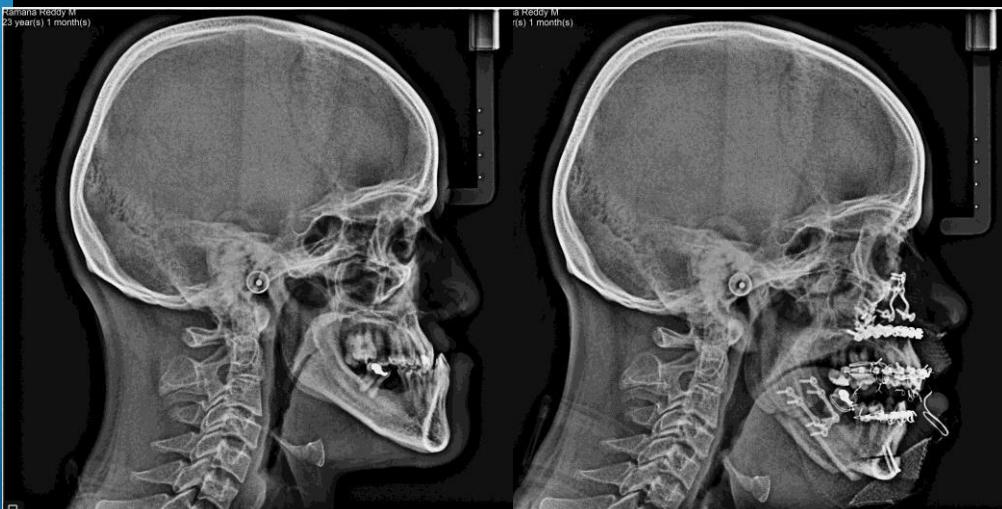

Indications of Lefort III Osteotomy

➤ Deficiency affecting

- Maxilla
- Malar
- Infraorbital area
- Naso-frontal area



Total Midface Hypoplasia

➤ Von Binders syndrome (Maxillo-nasal dysplasia)



Lefort III Osteotomy + BSSO

Osteotomy at LeFort III level with calvarial bone graft for inter positioning and BSSO



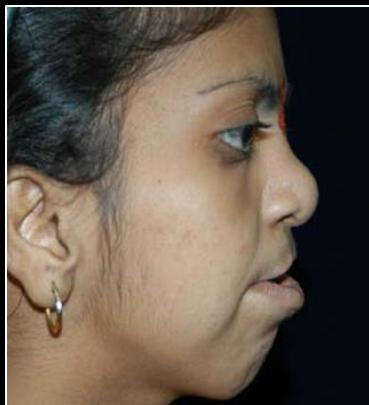

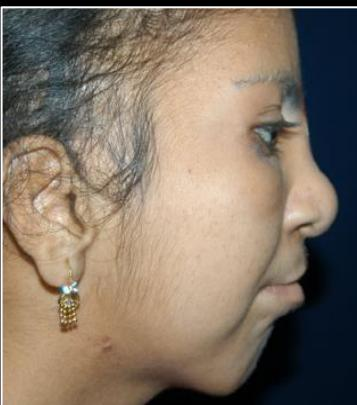

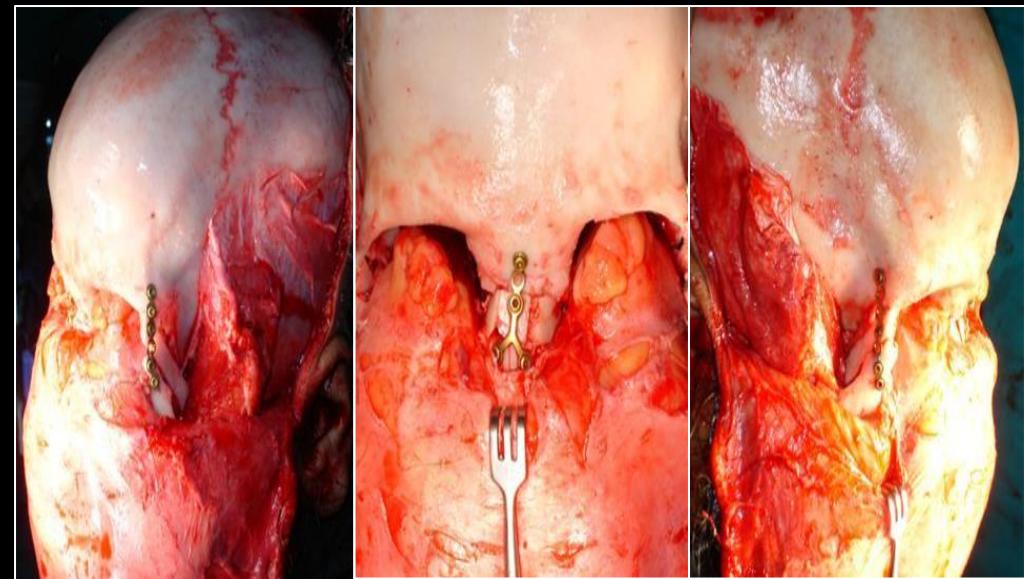

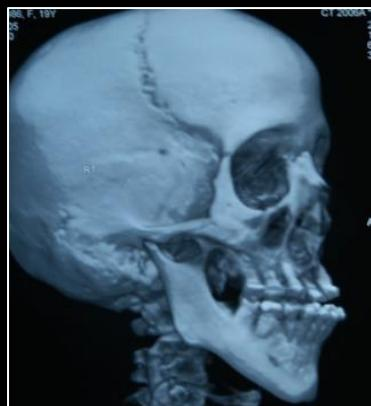

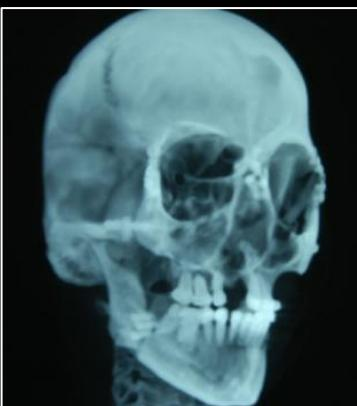

Pre op

1 year post op

Osteotomy cuts at LeFort III level with calvarial bone graft for inter positioning



LeFort I+III Osteotomy (Binders Syndrome)



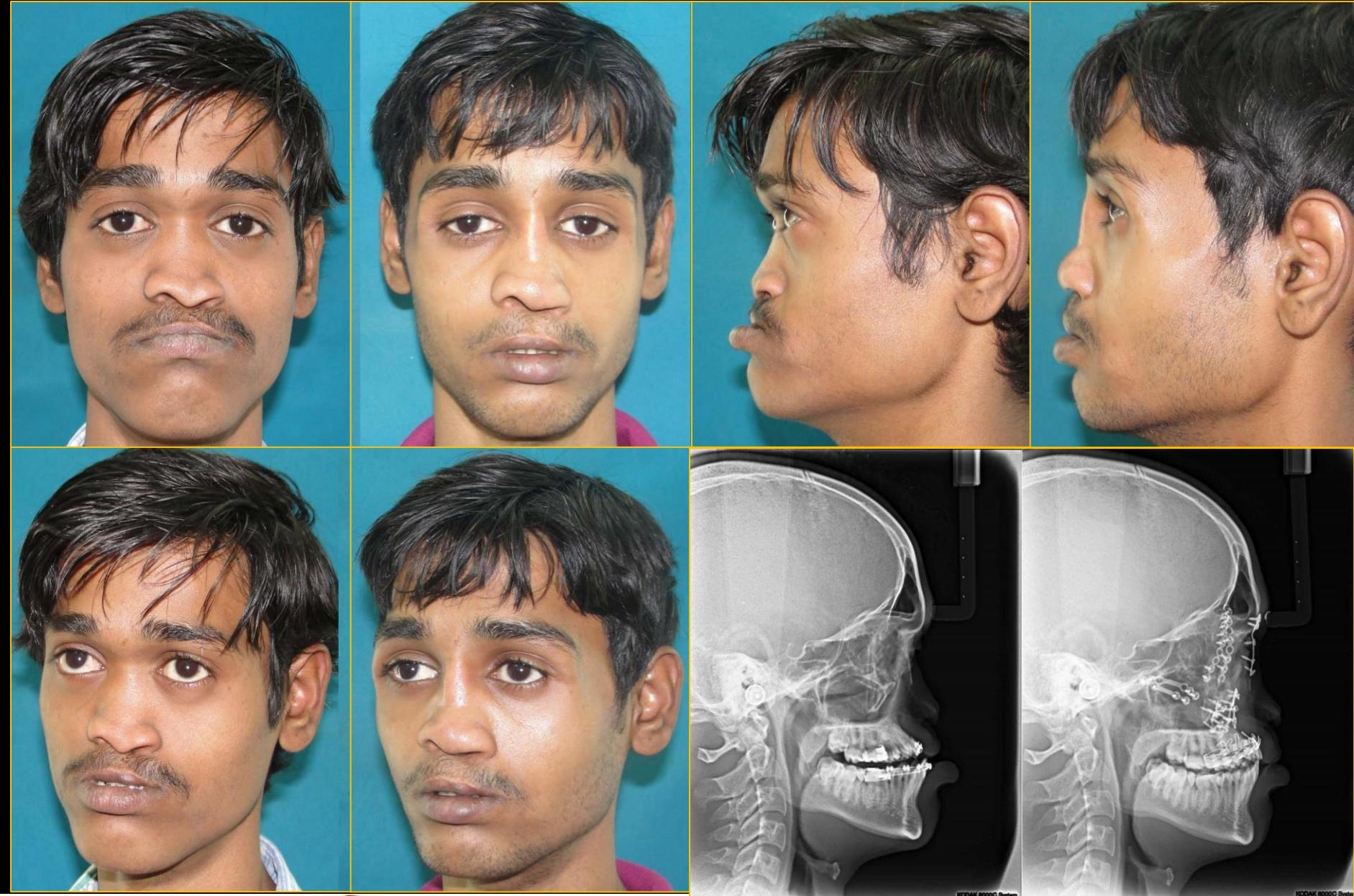

www.craniofacialinstitute.org

Midface Distraction for Secondary Cleft Maxilla



Different methods of distraction



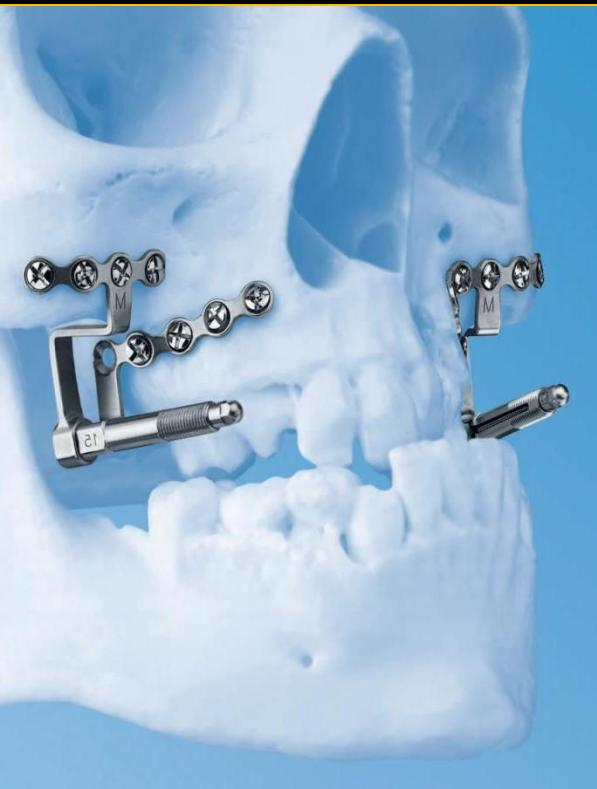

Internal Pull
Distraction



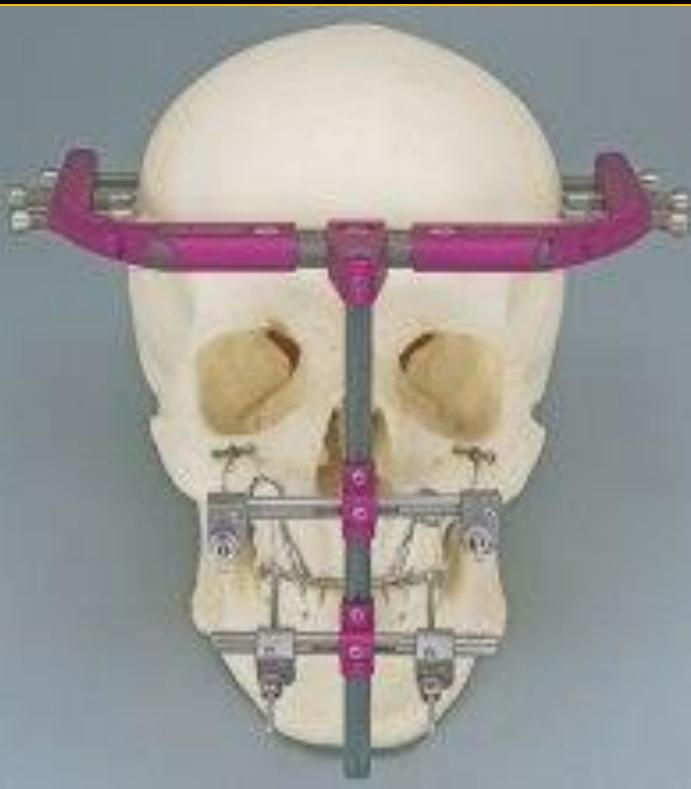

External Pull
Distraction



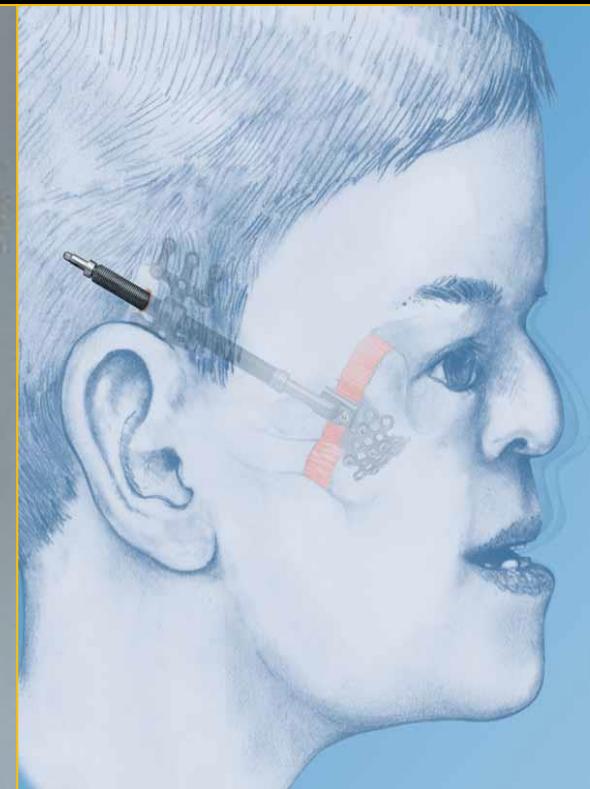

Internal Push
Distraction





Pre-op



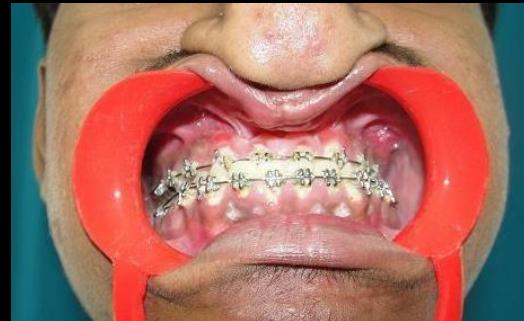

Intra-op

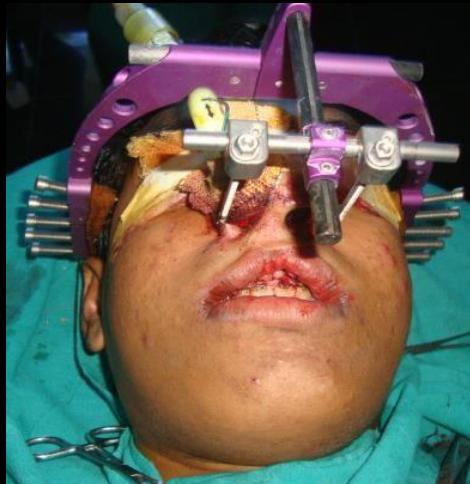

With Frame



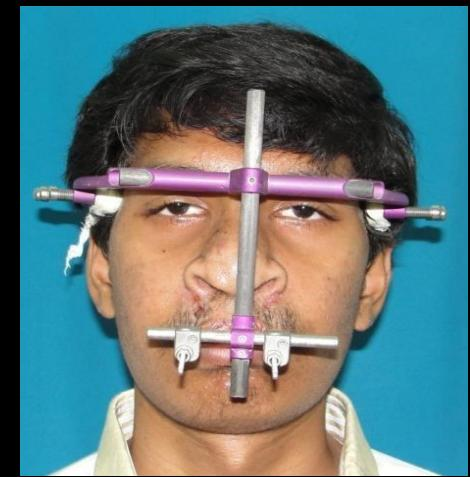

www.craniofacialinstitute.org

Surgical Procedure Distraction

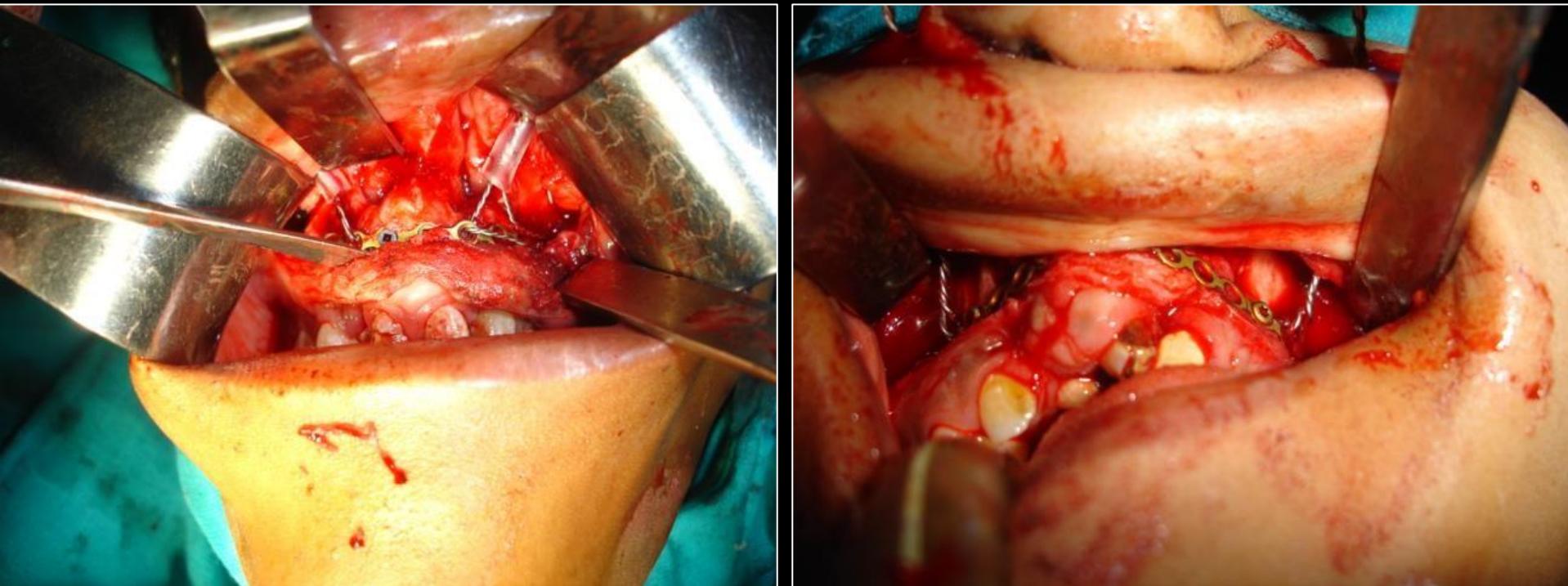

NEED FOR ANTERIOR BONE PLATE

- The anterior bone plate holds all cleft segments together thereby ensuring equal forward movement for all segments.
- It also provides an ideal anchorage for the distraction wires.



Performing a LeFort I Osteotomy

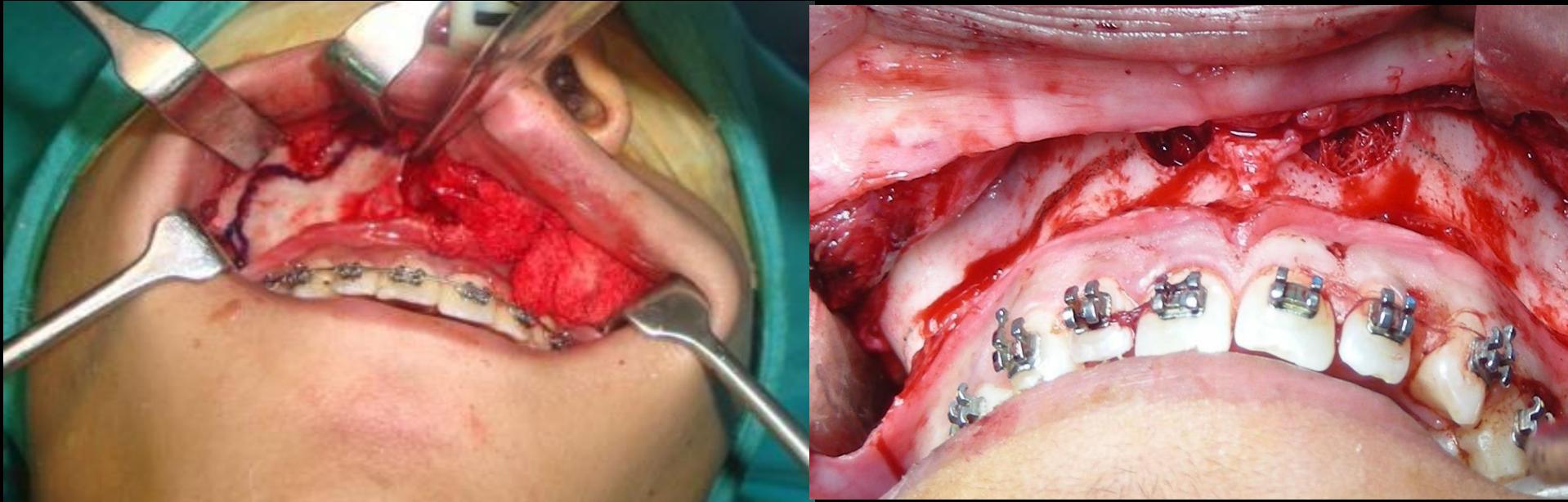

Osteotomy Cut

- The osteotomy cuts are placed 2-3mm higher than the conventional Lefort I ostetomy, to provide a cuff to place the plate and stability to the distracting segment.



Performing a LeFort I Osteotomy

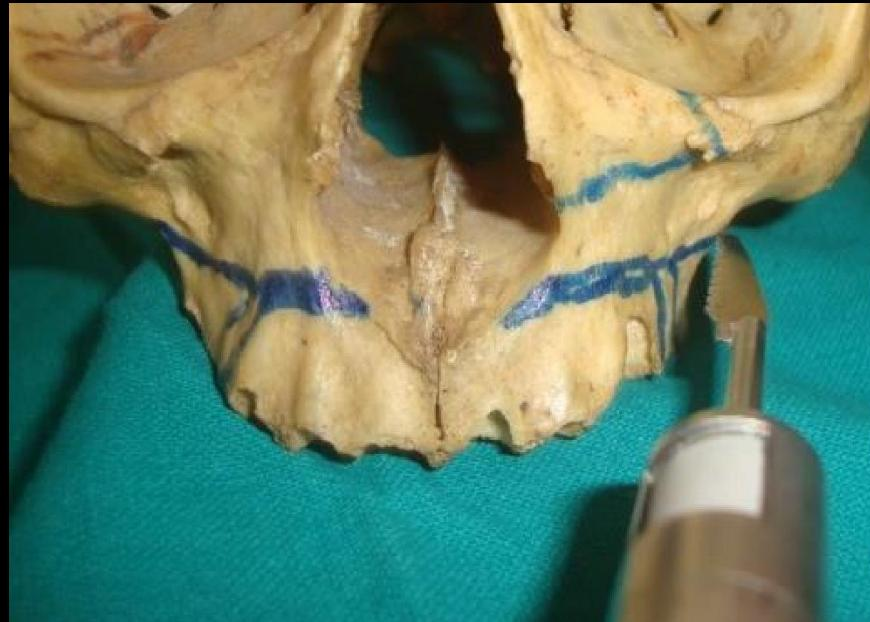

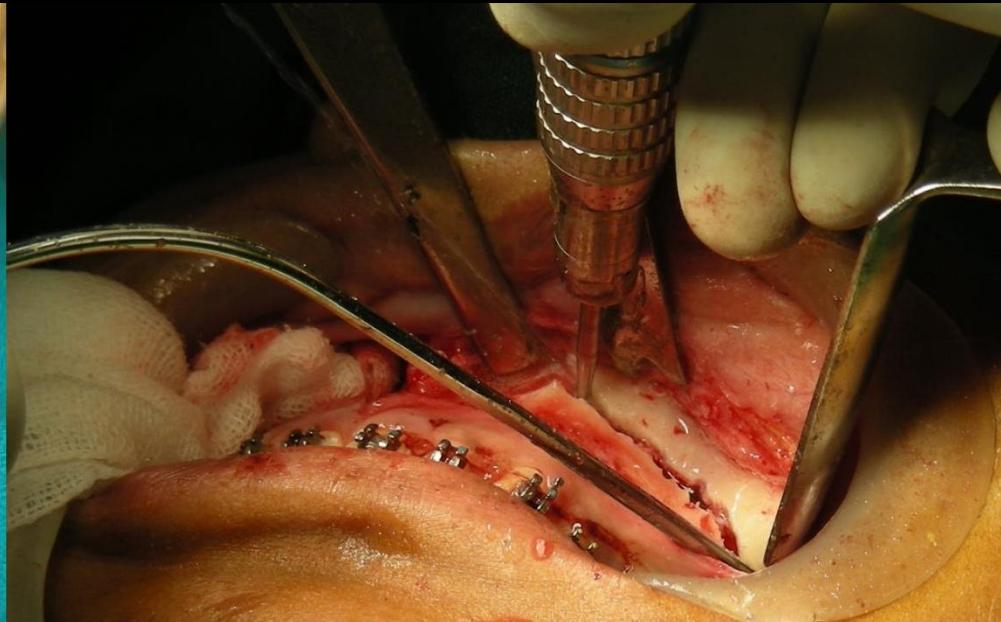

Anterior buccal osteotomy

- Done with reciprocating Saw with copious irrigation.



Performing a LeFort I Osteotomy



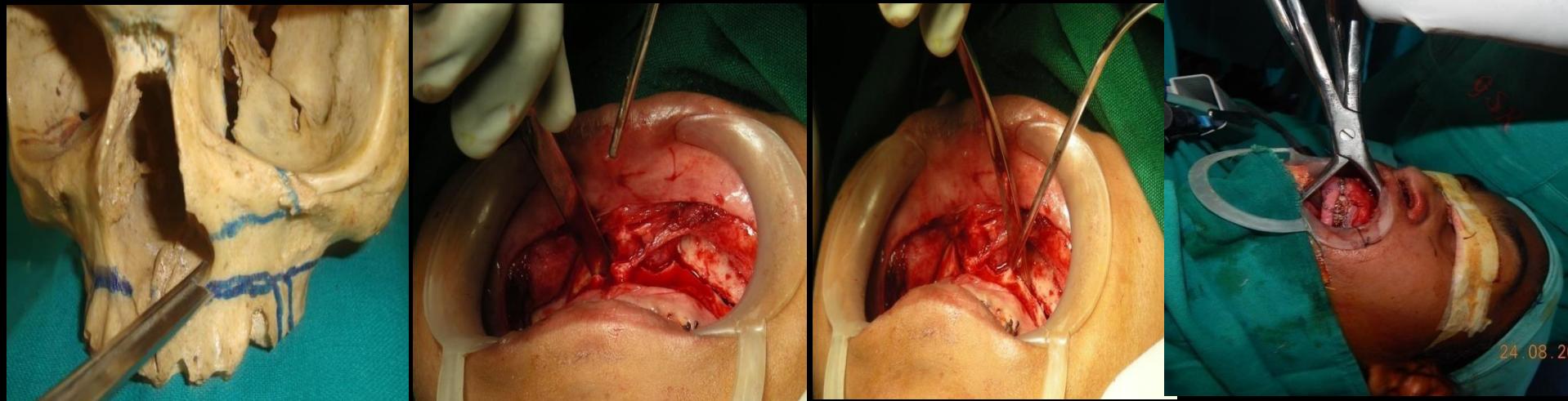

Medial and posterior wall osteotomy

- A thin guarded osteotome is used to tap gently and carefully to fracture the medial (lateral nasal wall) and posterior wall of maxilla.

Lefort I maxillary osteotomy with pterygoid disjunction & down fracture of maxilla is done. (radical mobilization in case of orthognathic surgery & minimal mobilization in distraction)





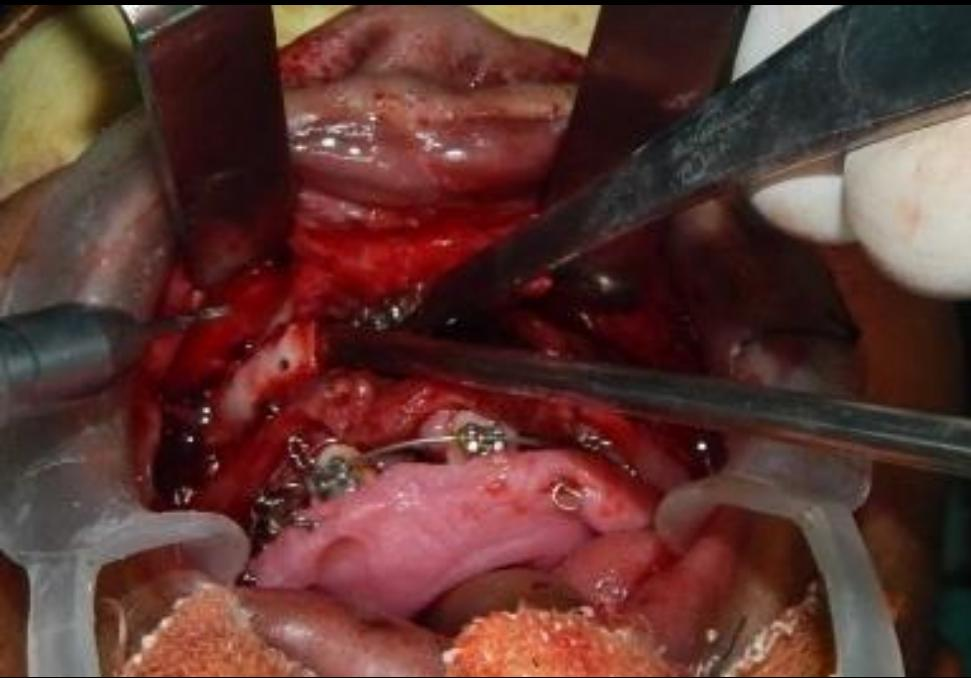

Holes are made on upper & lower segments
with #703 fissure bur



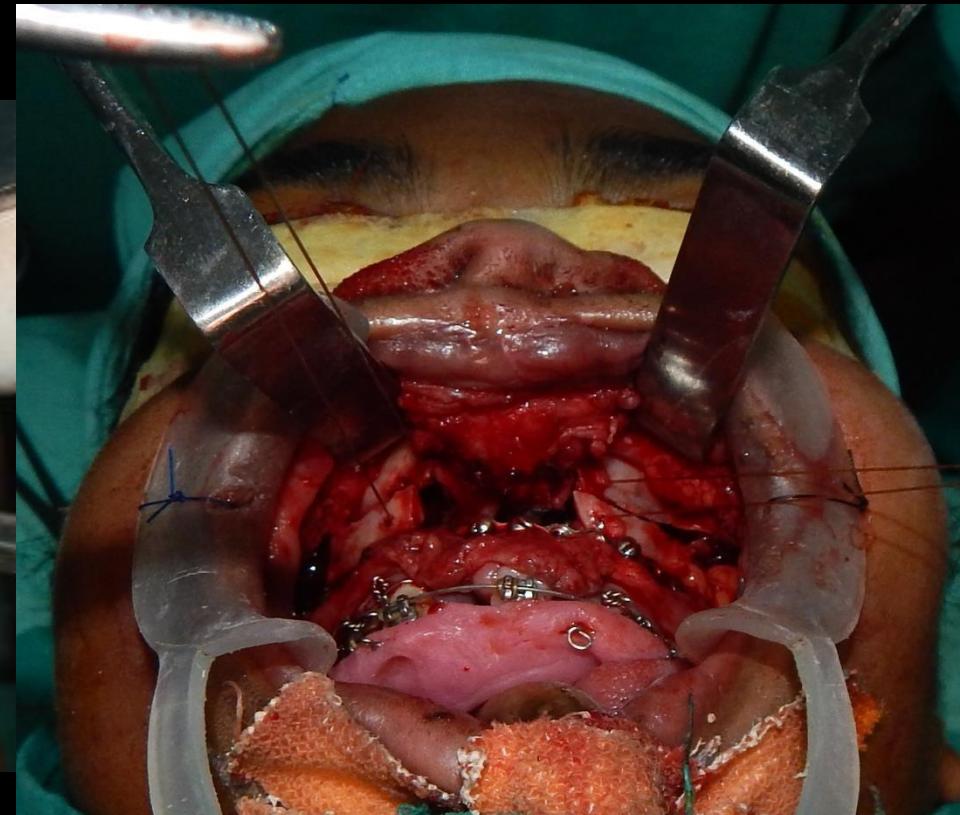

3- 0 Catgut Stay suture is used for
stabilization of segment





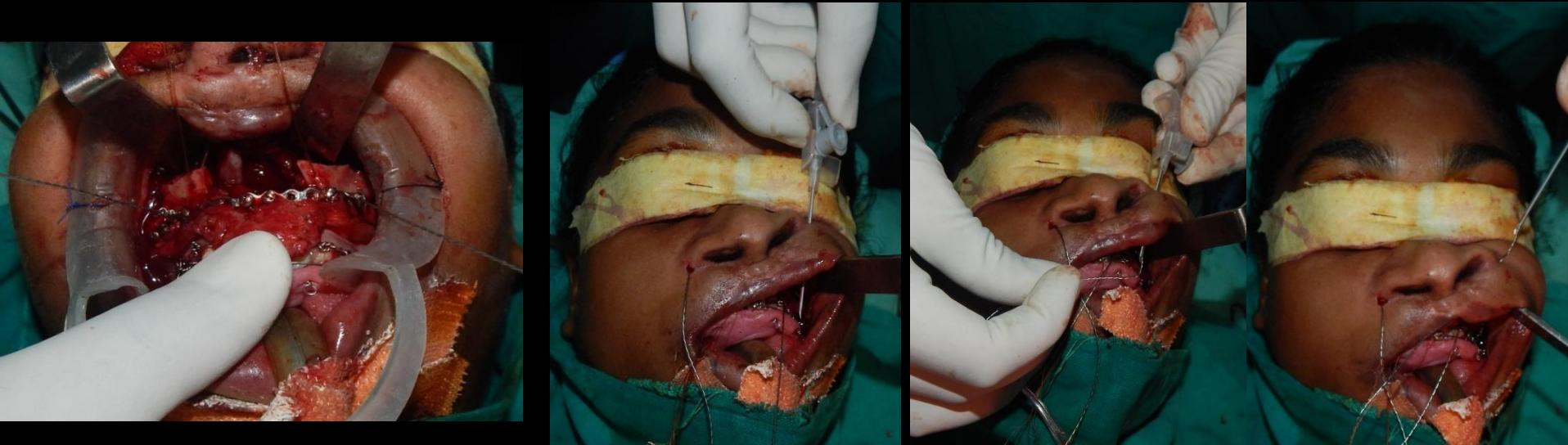

Attach double wire to plates in empty holes.

Pierce 18 gauge cannula at alar base.

Bring out the double wires through alar base



- Removal of head drape
- Painting with betadine in b/l temporal region.

• Marking on the face on forehead.

Vertical :-

Midline

Horizontal:-

1 inch above & parallel to
Supra orbital ridge

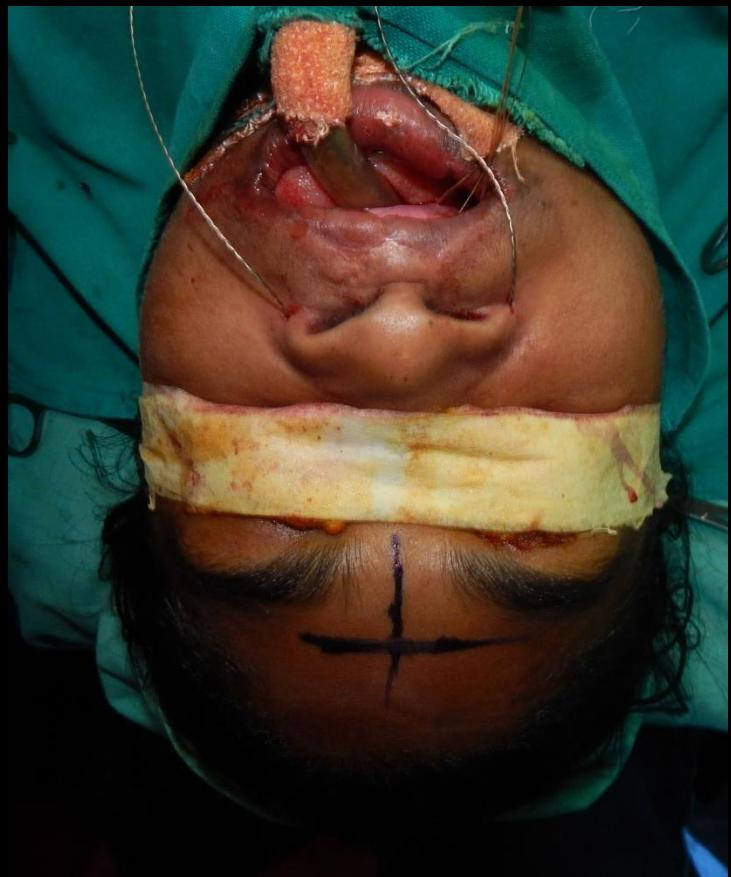

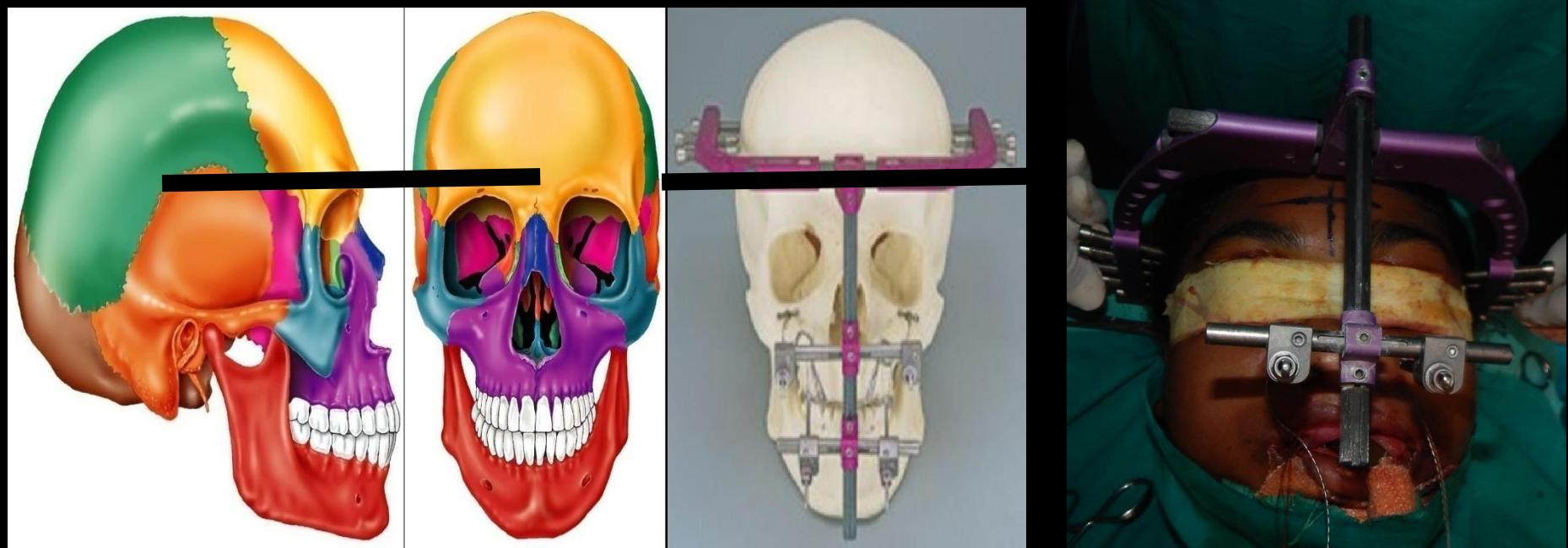

- PLACEMENT OF DISTRACTOR
- Anteriorly ensure it placed about 1 inch superiorly to the superior orbital rims
- Laterally ensure it is placed superior to the lateral temporal fossa



Fix Double wire to Frame

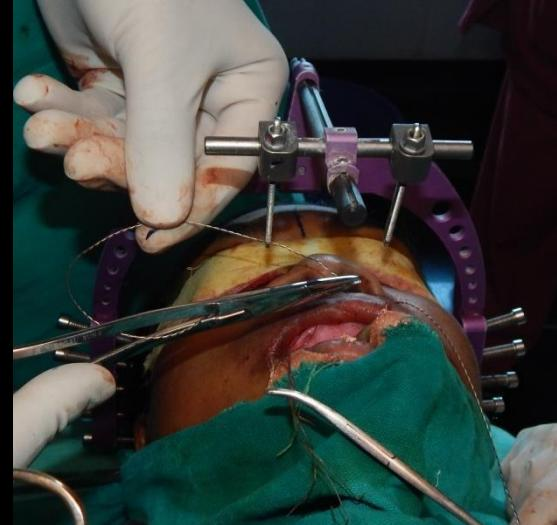

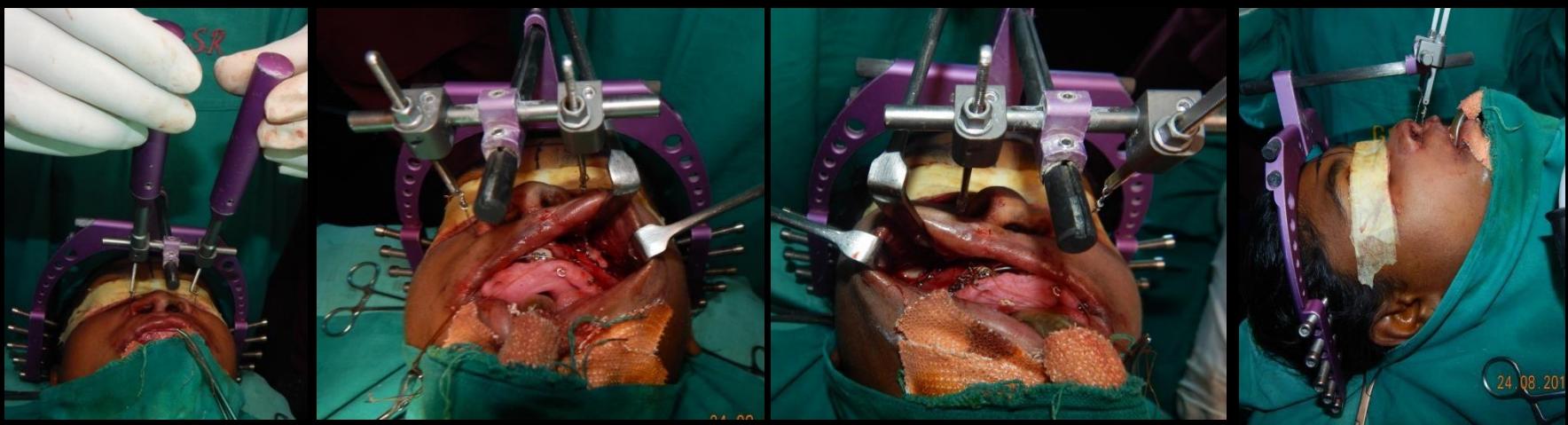

Check for complete movement of maxilla with distraction keys & Tie the catgut Suture



www.craniofacialinstitute.org

V – Y Closure of surgical site with 3-0 vicryl.



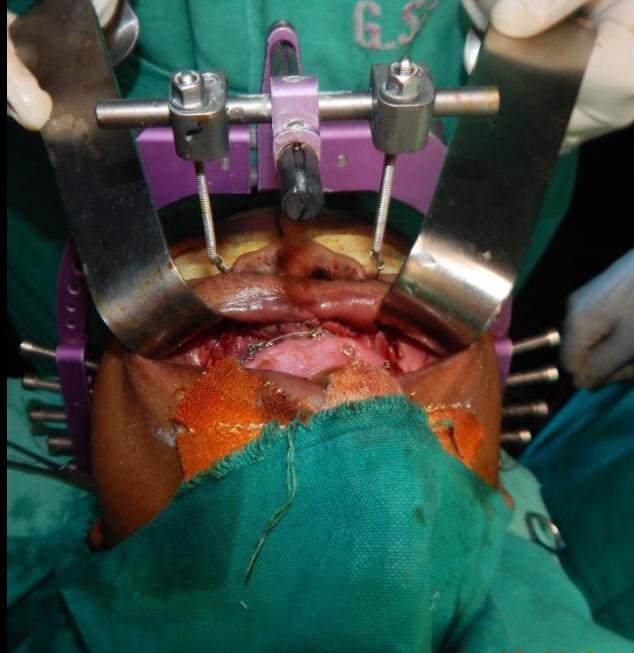

Placement of B/L Temporal Betadine Dressing.



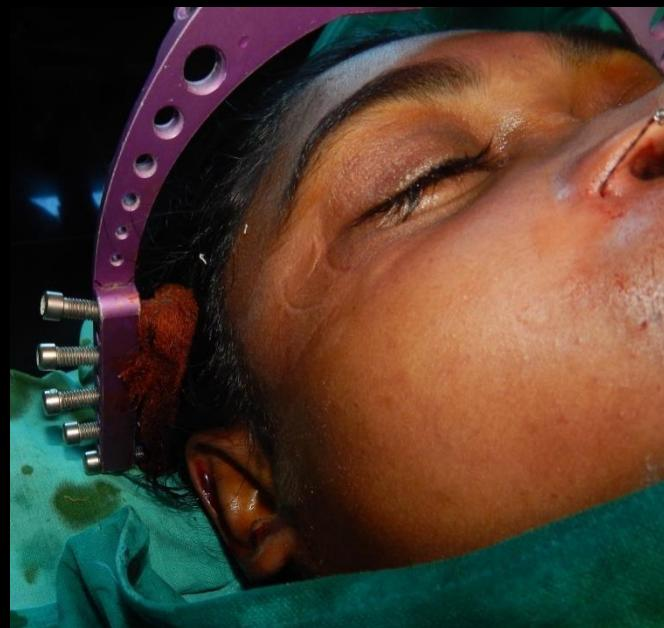

Distraction Protocol

- Latency period:
5 days following osteotomy and application of the device
- Active distraction:
1 mm per day(Morning,evening)
- Frame removal(under LA):
After 1 month of IMF
- Rigid retention(Wire IMF):
After complete distraction for 2 months
- Elastic retention (2 oz elastics):
2 in posterior & 2 in anterior region

8 weeks -24Hrs (box type)
8 weeks –night use only
- Radiographs (Post op) :
Lateral Cephalogram
Immediate post op, 3 months,
6 months,1 year

Long term outcomes..



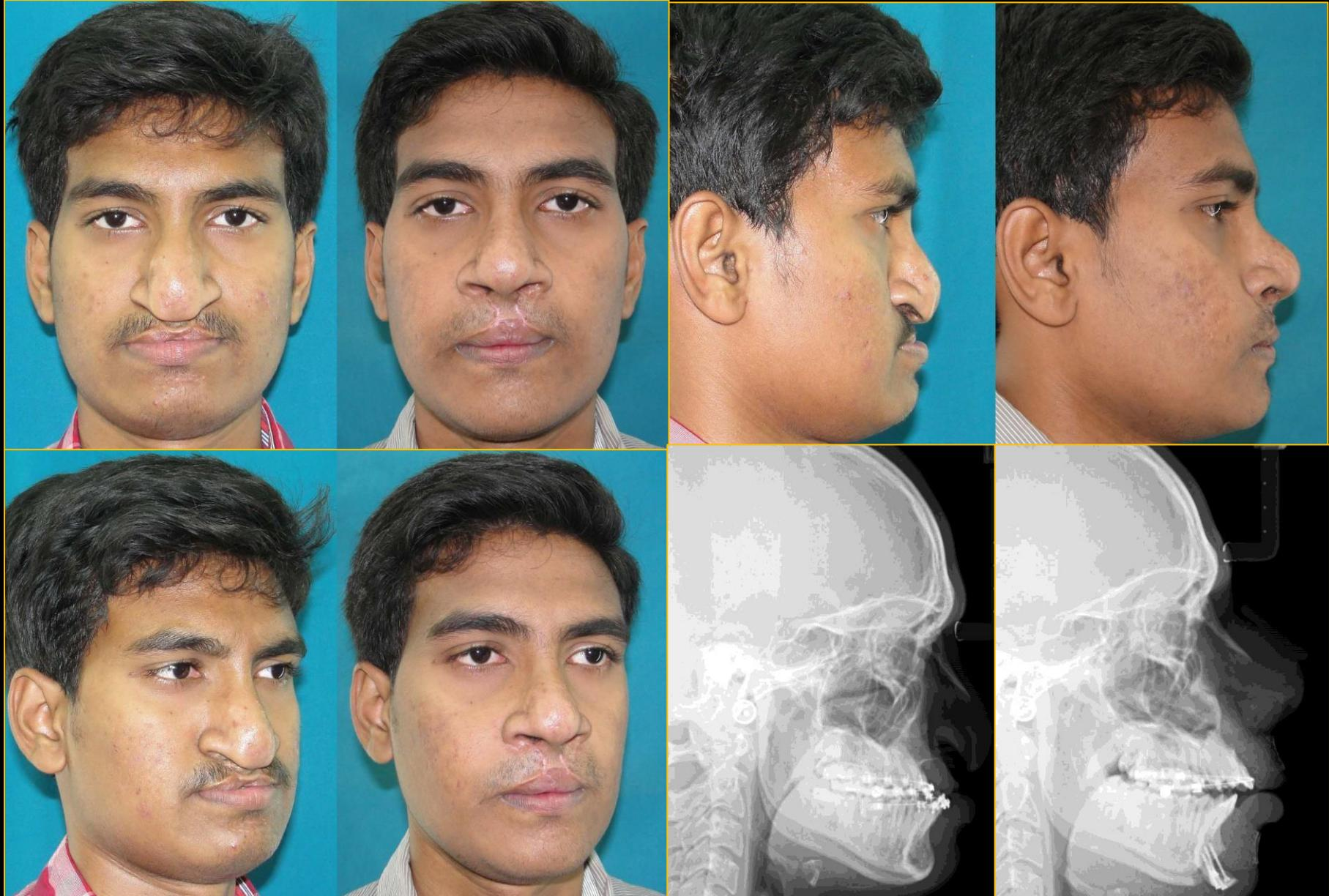

www.craniofacialinstitute.org

LeFort II Distraction



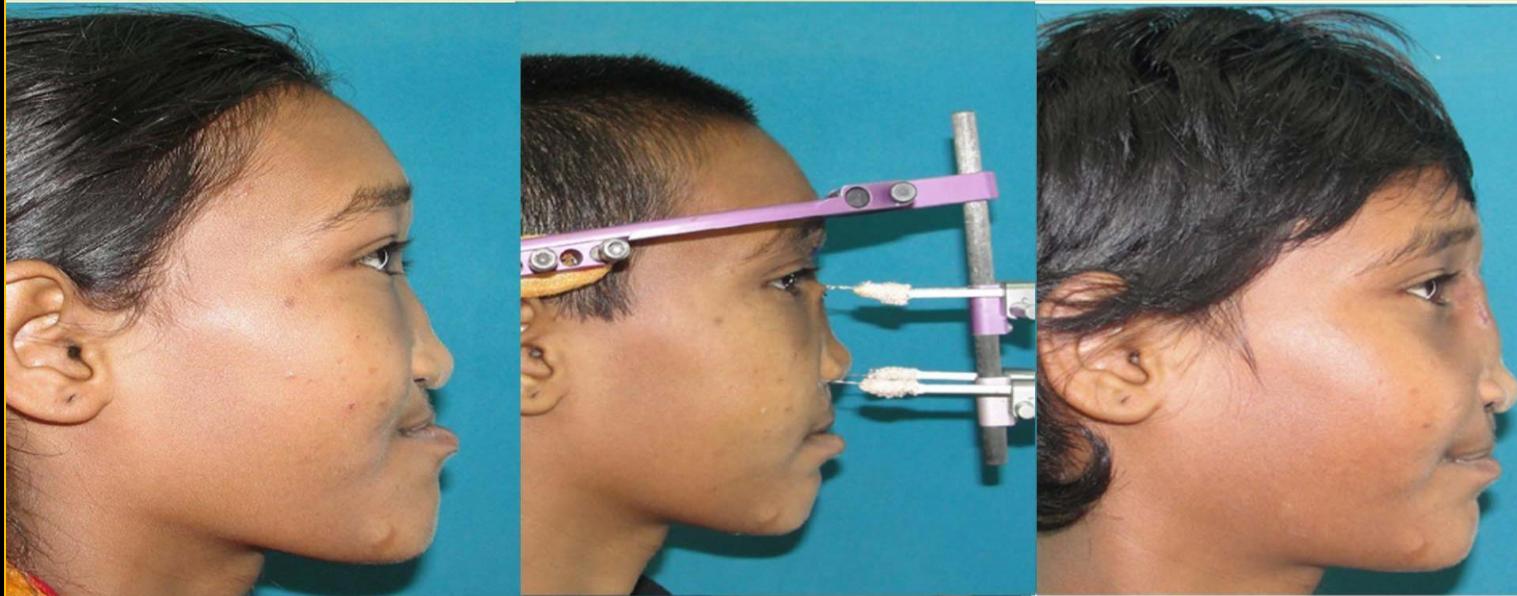

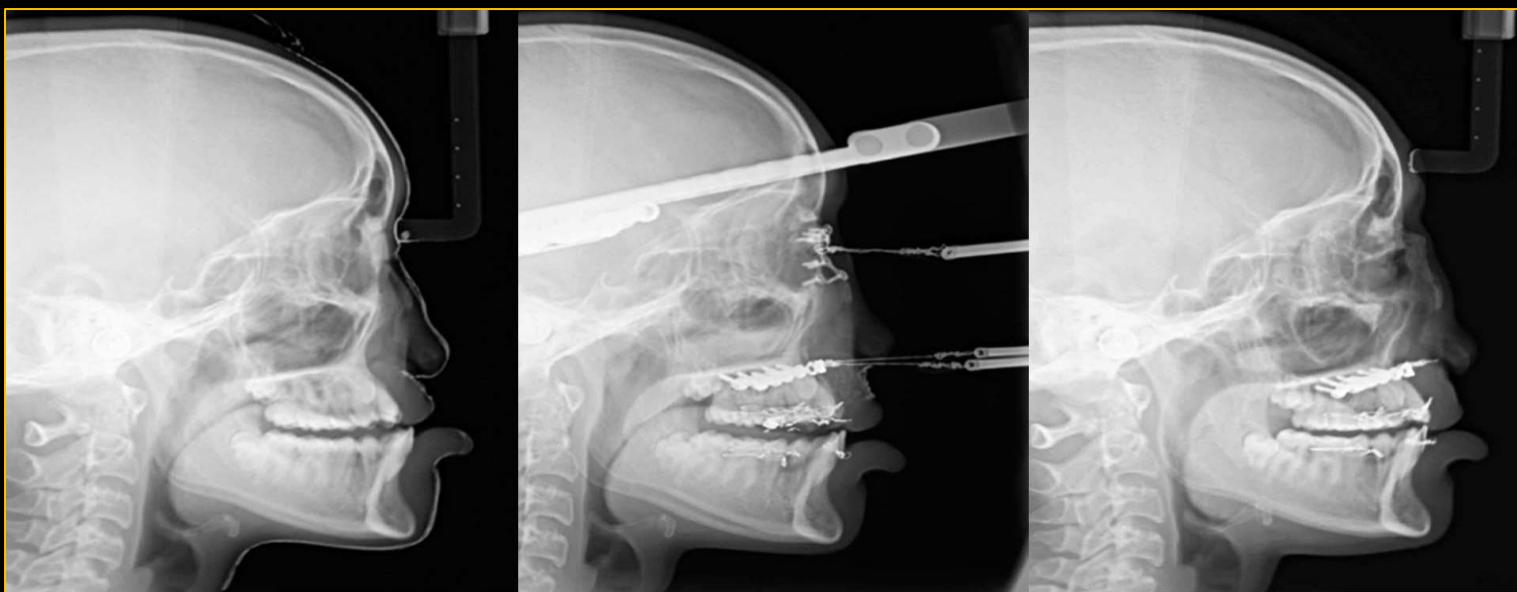

LeFort III Distraction



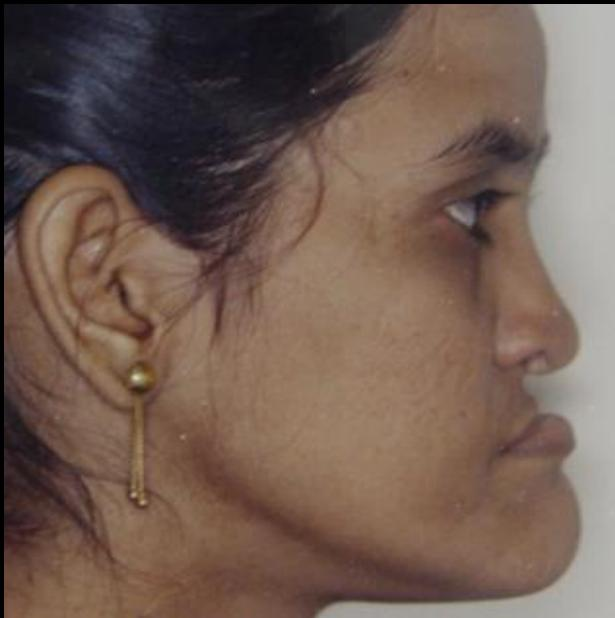

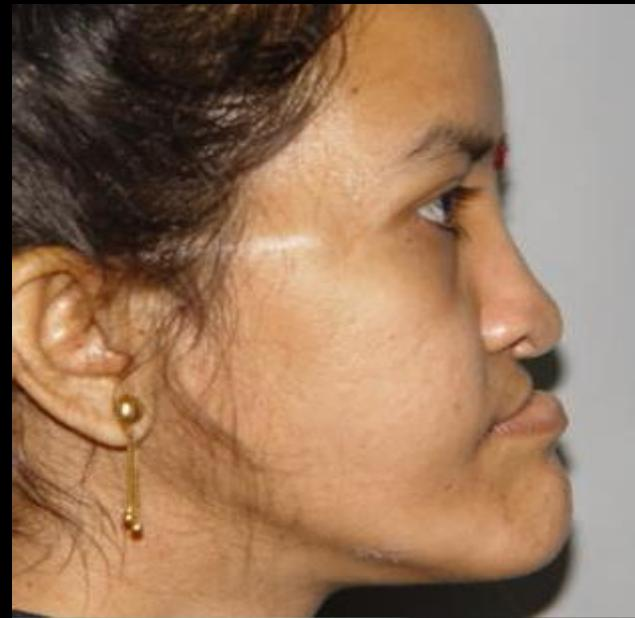

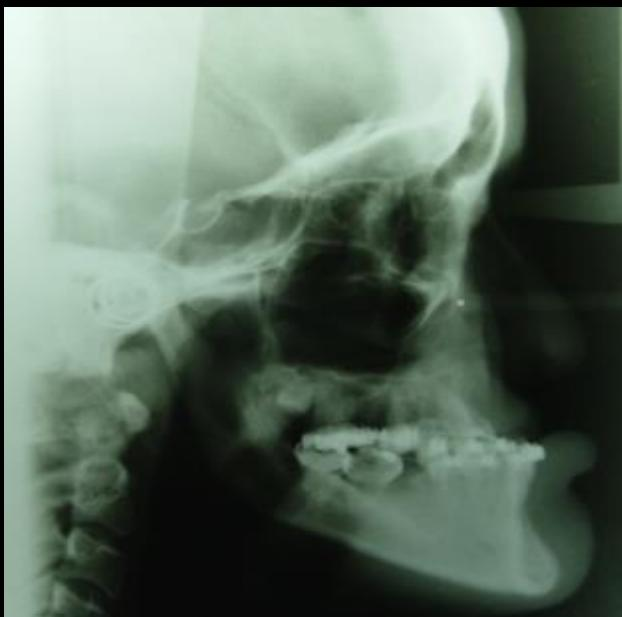

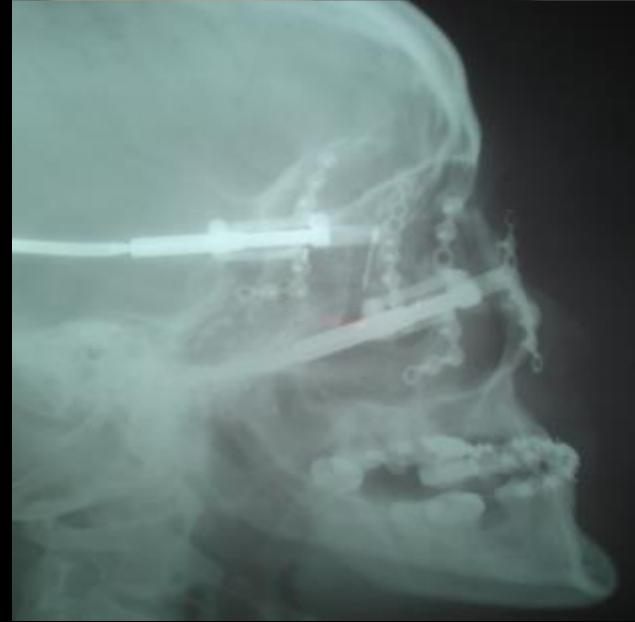

Complications

- **Intra operative Complications**
 - Hemorrhage
 - Bad Split/ Fracture
 - Nerve injury
 - Damage to the tooth buds



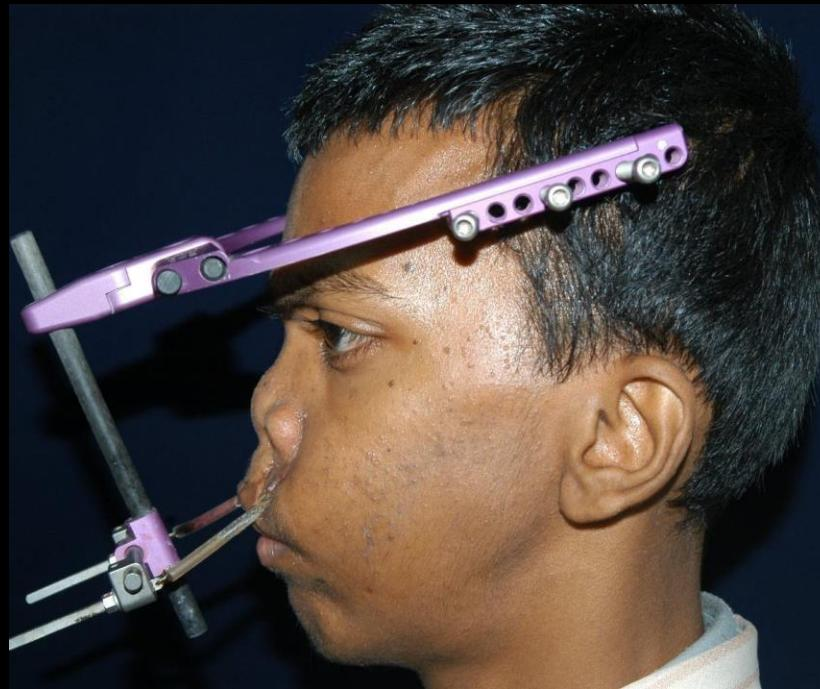

Postoperative Complications

-Intradistraction

- Pin infections, Pin and device loosening
- Device failure
- Inappropriate distraction vector/Frame migration

-Premature consolidation

-Coronoid process interference

-Fibrous Pseudoarthrosis

-Trismus

Postdistraction

- Delayed Consolidation
- Premature Consolidation
- Malocclusion
- Growth Disturbances



Anterior Maxillary Distraction



Anterior Maxillary Distraction

Indications

- Unilateral or bilateral cleft with normal transverse relation at the molars
- Arch length
- Class I molar relation but anterior reverse overjet.
- In cases where maxillary length are severely compromised to work with in orthodontic perspective

Contraindications

- Unilateral or bilateral cleft with posterior cross bite
- With missing anchor teeth
- Clefts with anterior open bite
- Severe maxillary deficiency
- Cases with adequate arch length
- Cases with severe scarring.
Eg-
Anterior fistula closure with tongue flap,
Buccal myomucosal flap.



Anterior Maxillary Distraction (Advantages over High LeFort I Distraction)

Benefits

- Less morbidity
- Less cumbersome for the patient comparative to RED
- Easy activation
- Easy retention
- Gives chance for alignment of premolars which are most often sacrificed due to arch length discrepancies
- Minimal or no post operative change in speech adaptation

Drawbacks

- Vector control
- Precise surgical cuts between the roots of anchor teeth
- Selective cases
- Limitation if length of expansion and may require second appliance to be fabricated to achieve the desired length of distraction.
- Appliance failure

Pre and Post-Op

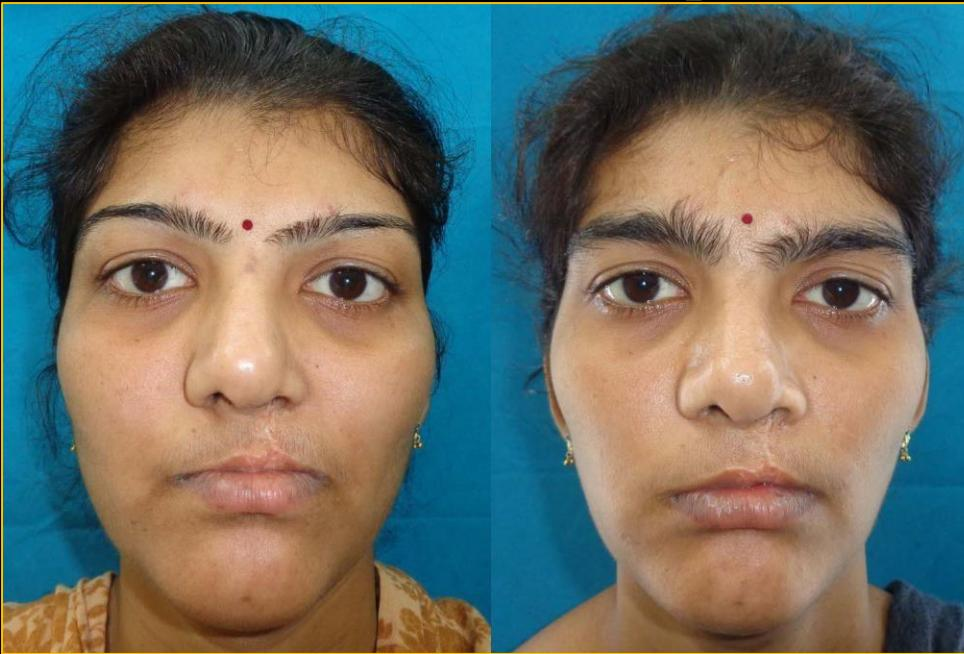

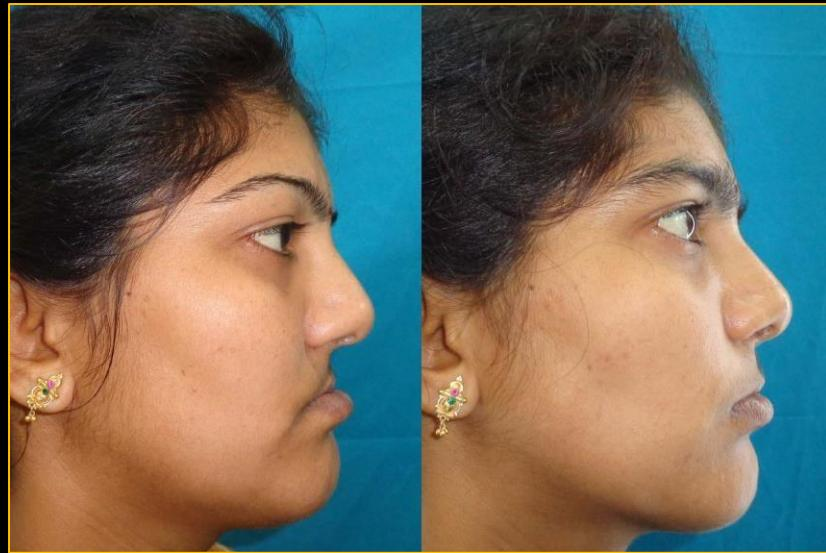

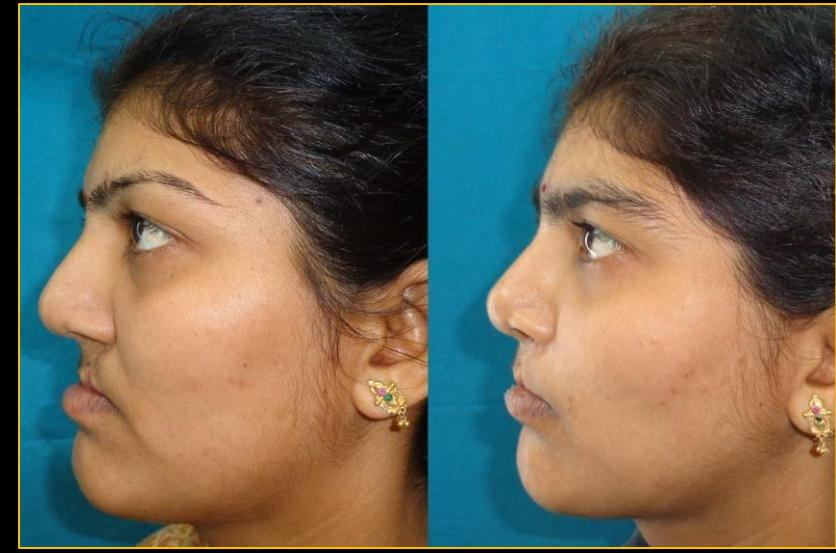

www.craniofacialinstitute.org

Intraop



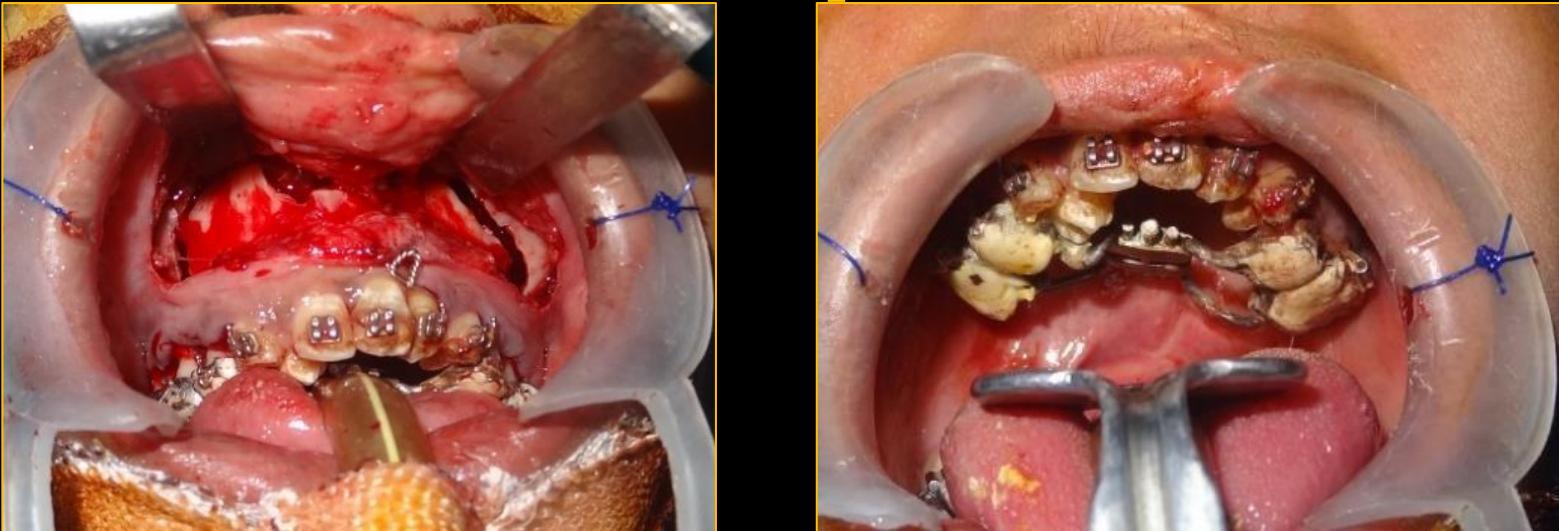

Pre and Post-Op X-rays

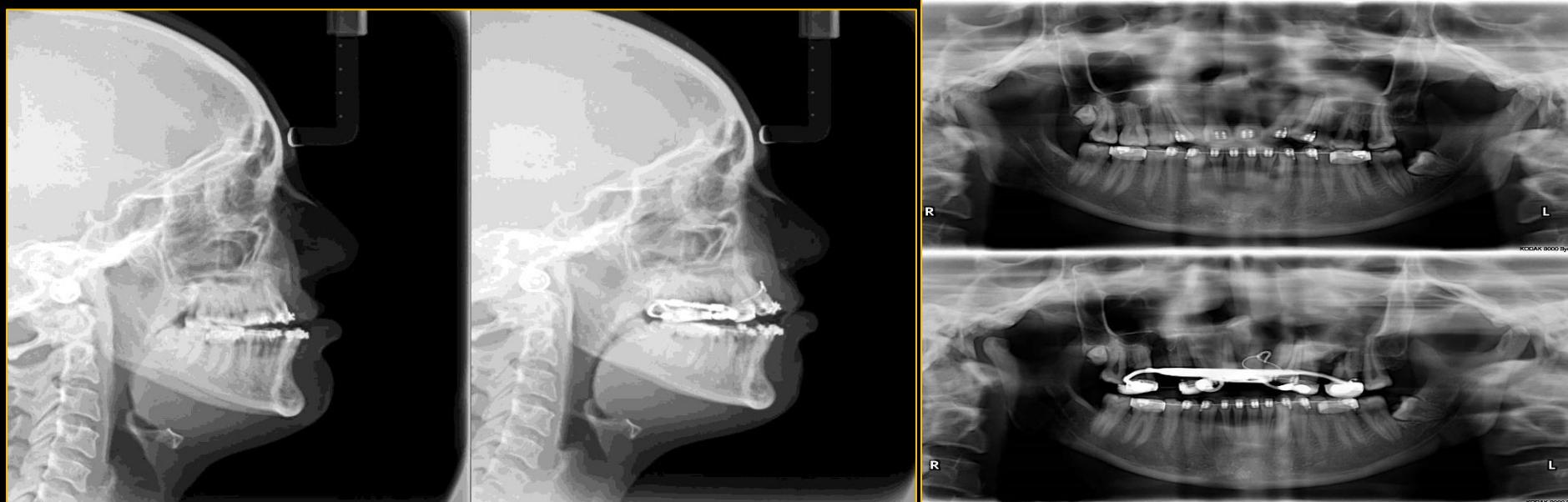

www.craniofacialinstitute.org

Pre and Post-Op (Modified AMD with winged osteotomy)



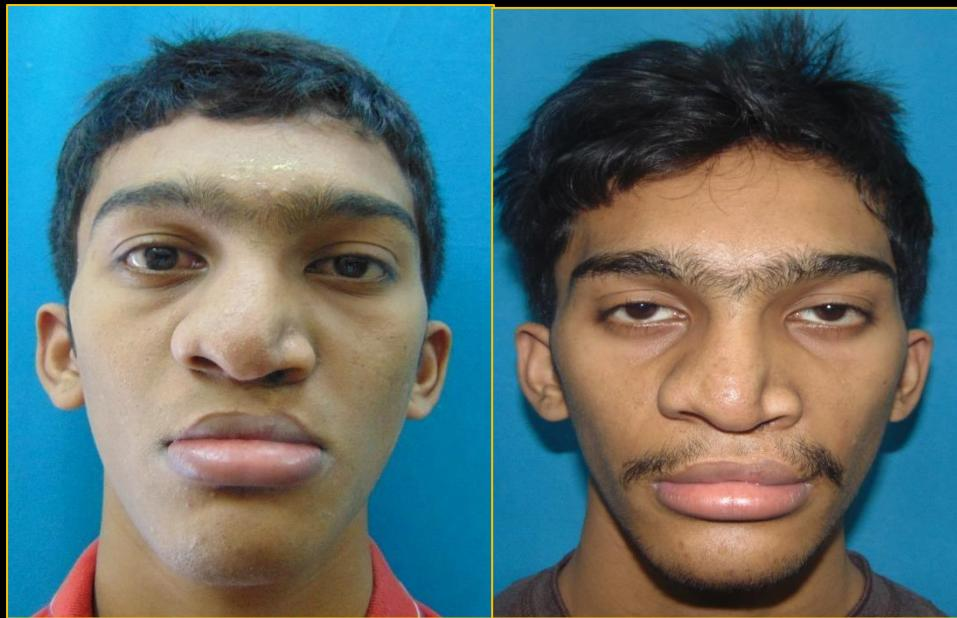

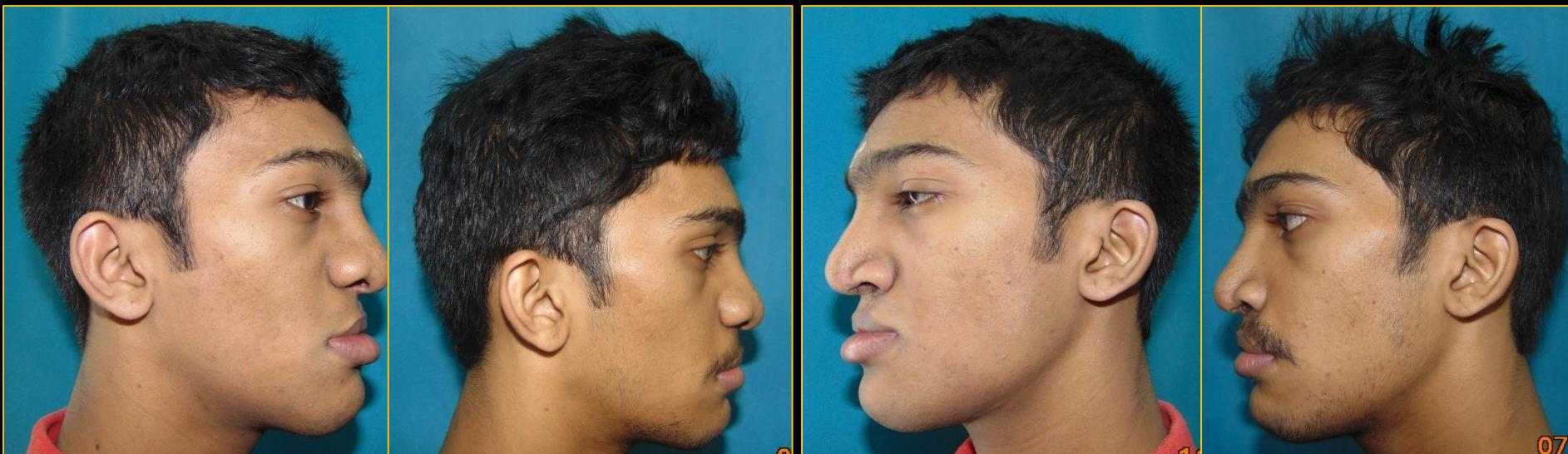

Modified AMD with winged osteotomy



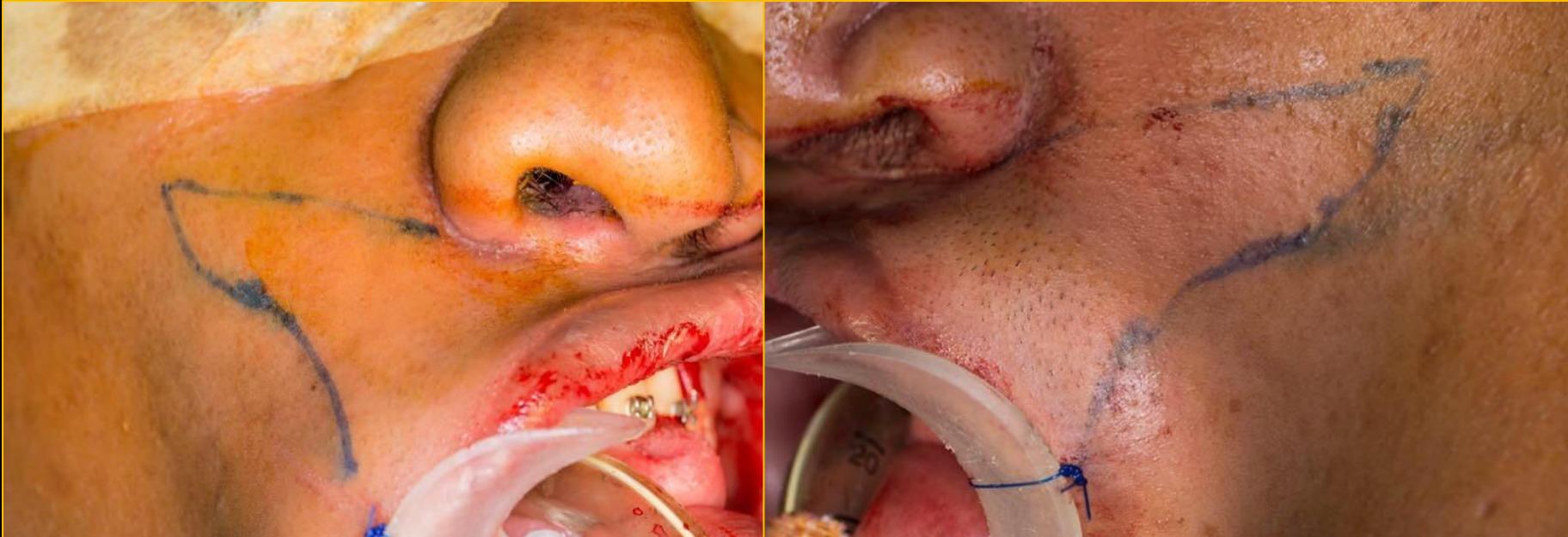

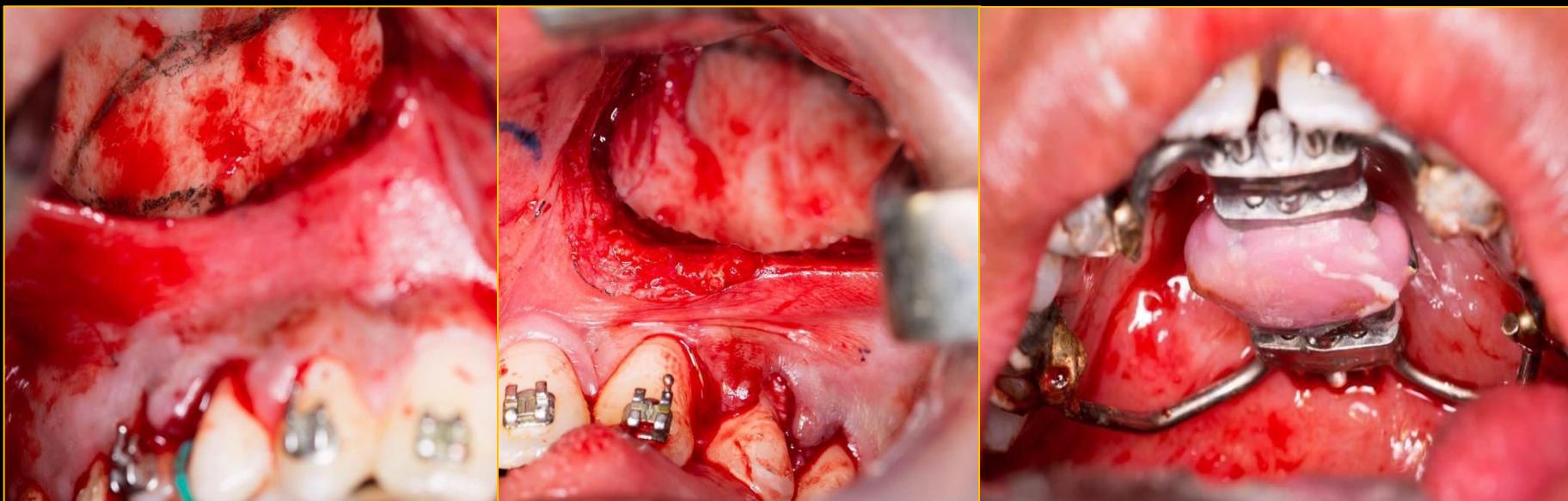

www.craniofacialinstitute.org

P
R
E
O
P



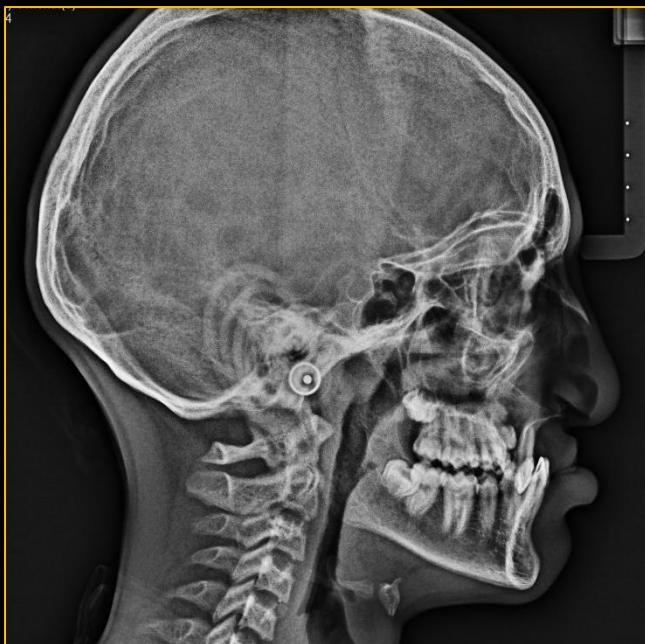

P
O
S
T
O
P



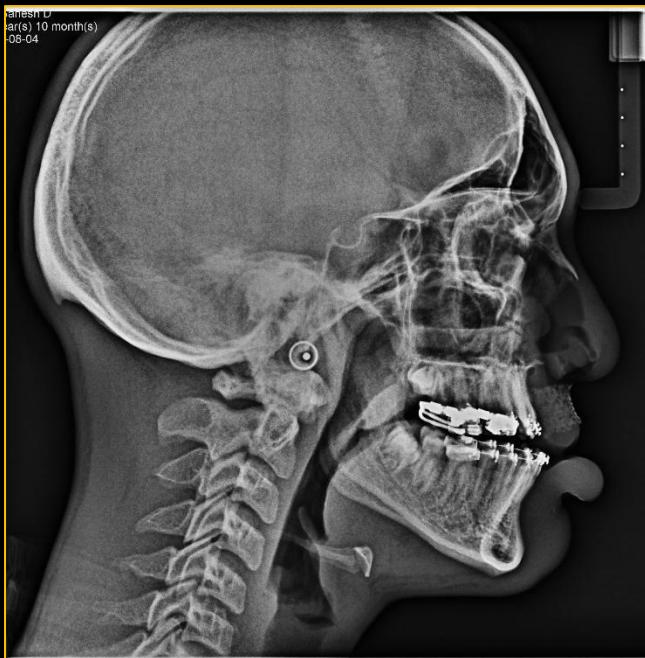

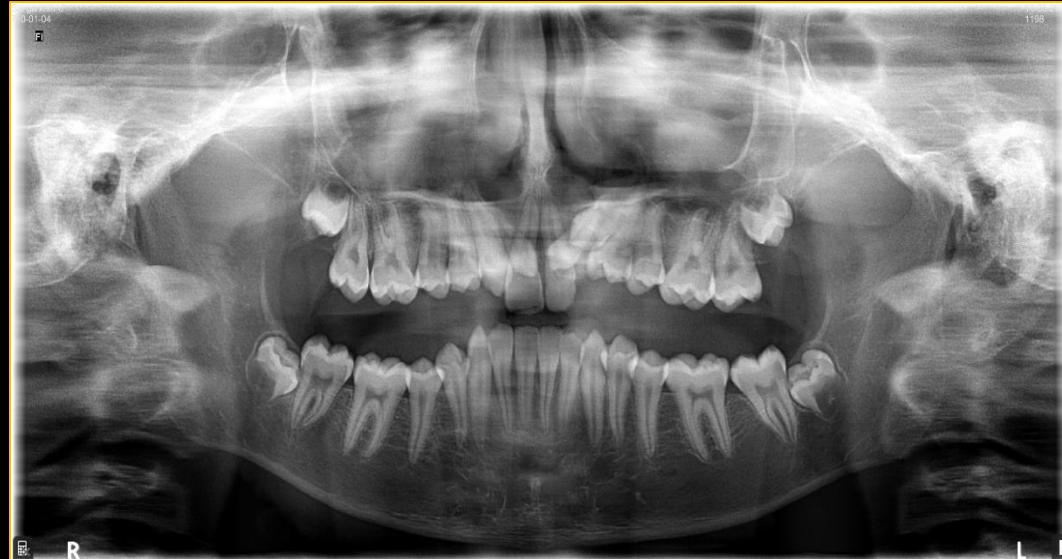

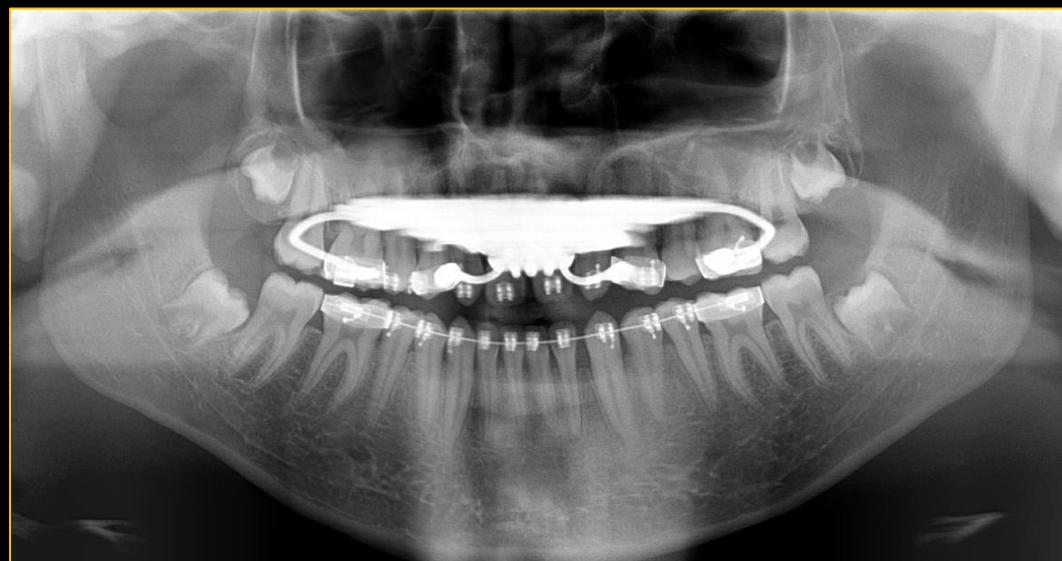

www.craniofacialinstitute.org



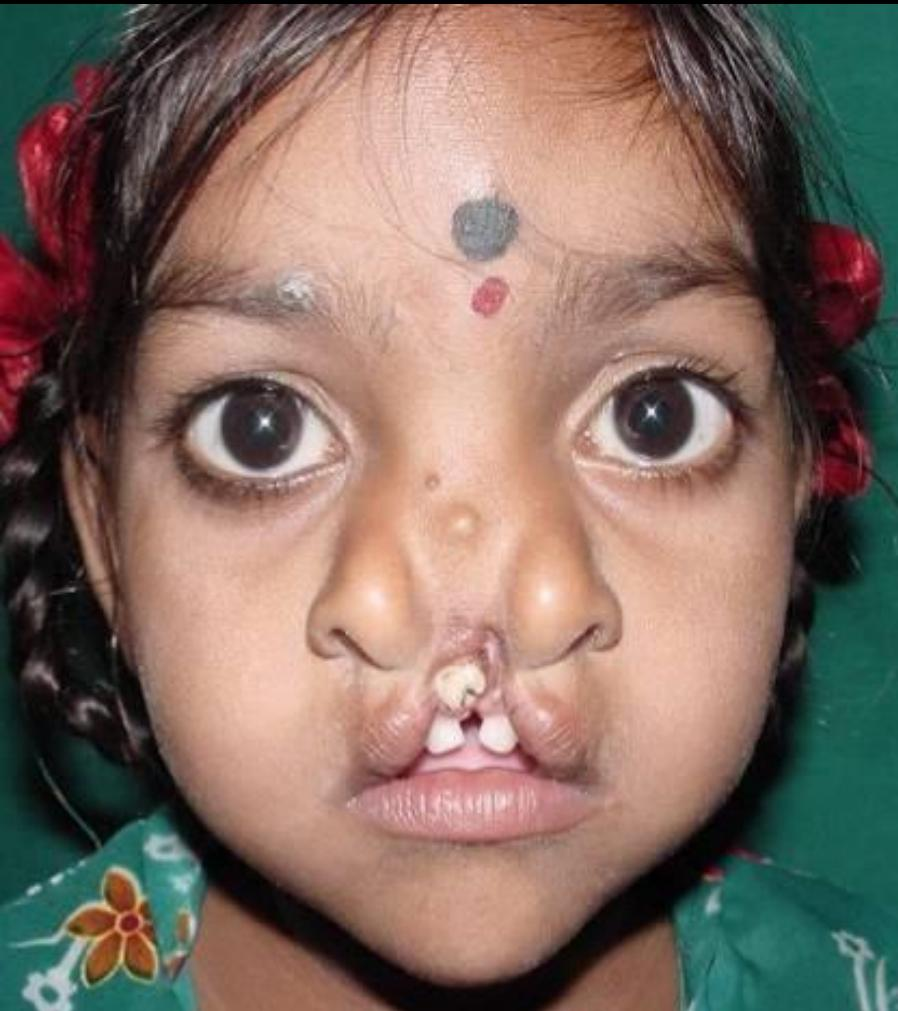

Bring the Smile Back



www.craniofacialinstitute.org